# Ibuprofen-Induced Bullous Leukocytoclastic Vasculitis

Kimberly A. Davidson, King of Prussia, Pennsylvania Franziska Ringpfeil, MD, Philadelphia, Pennsylvania Jason B. Lee, MD, New York, New York

#### GOAL

To discuss a case of ibuprofen-induced bullous leukocytoclastic vasculitis (LCV)

#### OBJECTIVES

Upon completion of this activity, dermatologists

and general practitioners should be able to:

- 1. List the drugs implicated as causative agents of bullous eruptions.
- 2. Discuss the diagnosis of suspected drug-related bullous eruptions.
- 3. Describe the distinguishing characteristics that separate bullous LCV from other bullous eruptions.

#### CME Test on page 308.

This article has been peer reviewed and approved by Michael Fisher, MD, Professor of Medicine, Albert Einstein College of Medicine. Review date: March 2001.

This activity has been planned and implemented in accordance with the Essentials and Standards of the Accreditation Council for Continuing Medical Education through the joint sponsorship of Albert Einstein College of Medicine and Quadrant HealthCom, Inc. The Albert Einstein College of Medicine is accredited by the

ACCME to provide continuing medical education for physicians.

Albert Einstein College of Medicine designates this educational activity for a maximum of 1.0 hour in category 1 credit toward the AMA Physician's Recognition Award. Each physician should claim only those hours of credit that he/she actually spent in the educational activity.

This activity has been planned and produced in accordance with ACCME Essentials.

A dramatic case of ibuprofen-induced bullous leukocytoclastic vasculitis (LCV) is described in a patient with a history of prior sensitization to ibuprofen, a common household nonsteroidal antiinflammatory drug (NSAID) that has few reported adverse skin reactions. Bullous LCV is a relatively rare clinical presentation of LCV, which requires differentiation from other blistering diseases,

Ms. Davidson is from Jefferson Medical College, Thomas Jefferson University, King of Prussia, Pennsylvania. Dr. Ringpfeil is from Jefferson Medical College, Thomas Jefferson University, Philadelphia, Pennsylvania. Dr. Lee is from the Ackerman Academy of Dermatopathology, New York, New York. Ms. Davidson is a medical student. Dr. Ringpfeil is an Assistant Professor in the Department of Dermatology and Cutaneous Biology. Dr. Lee is an Associate.

Reprints: Jason B. Lee, MD, 145 E 32nd St, 10th Floor, New York, NY 10016.

including bullous erythema multiforme, bullous fixed drug eruption, linear IgA bullous dermatosis, and bullous pemphigoid. The distinctive histopathologic changes of leukocytoclastic vasculitis readily distinguish this bullous eruption from the others.

Leukocytoclastic vasculitis (LCV) has many different clinical manifestations, including macules, papules, nodules, vesicles, bullae, and ulcers.<sup>1</sup> The etiology of LCV is just as protean, which includes various infections, cryoglobulinemia, connective tissue diseases, and drugs.<sup>2</sup> Bullae are a relatively rare clinical presentation of LCV, which requires differentiation from other blistering diseases, including drug-induced blistering eruptions. A dramatic case of ibuprofen-induced bullous LCV is

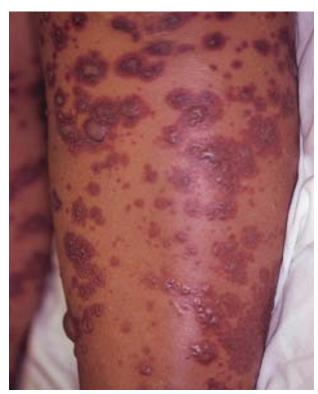

Figure 1. Multiple bullae with surrounding purpura on the thigh.

described in a patient with a history of prior sensitization to ibuprofen, a common household nonsteroidal anti-inflammatory drug (NSAID) with few reported adverse skin reactions.

# **Case Report**

A 65-year-old African American woman presented to the emergency department with a 5-day history of a progressively worsening blistering eruption on the legs and arms bilaterally without systemic symptoms. The patient had diabetes mellitus and hypertension, for which she was on insulin, furosemide, amlodipine, enalapril, and potassium for the past several years. The only new medication she reported was Advil<sup>®</sup>, which she ingested 2 days prior to the eruption, despite her history of an allergic rash to ibuprofen in the past. The patient was unaware that Advil contained ibuprofen. On physical examination, she had multiple tense hemorrhagic bullae with surrounding purpura on the lower extremities and forearms bilaterally (Figures 1 and 2). There were few flaccid bullae, vesicles, and erosions on the extremities. There was no mucosal involvement. The patient was afebrile, and her overwhelming complaint was pain. The laboratory studies were remarkable for elevated sedimentation rate and positive antibody titer for hepatitis A but not B and C. Serial urinalysis results showed no evidence of hema-

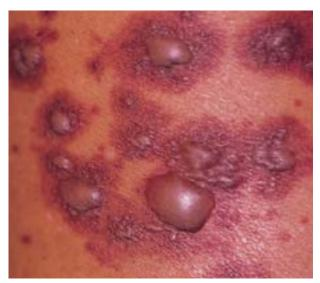

Figure 2. Close-up view of the bullae.

turia. Complete blood count, blood urea nitrogen level, creatinine level, and liver function test results were all within normal limits.

A punch biopsy revealed an intraepidermal blistering process (Figure 3) with a superficial and middermal perivascular and interstitial infiltrate composed of neutrophils and their nuclear dust. There were extravasated red blood cells and fibrin deposition around some of the vessels (Figure 4). Direct immunofluorescence revealed deposits of IgM and IgA within the vessel walls consistent with immune-complex-mediated vasculitis. A diagnosis of ibuprofen-induced bullous LCV was made based on the history and the temporal association with presence of no other etiology of LCV. The hepatitis A titer was assumed to be convalescent, as the patient had no current or recent symptoms of hepatitis. The patient was treated with oral prednisone starting at 60 mg a day and tapering over the subsequent 3 weeks. The eruption cleared within that period. Some of the bullae healed with mild scarring.

# Comment

Diverse heterogeneous bullous eruptions can be induced by drugs, which include bullous erythema multiforme (EM), toxic epidermal necrolysis (TEN), bullous fixed drug eruption, pseudoporphyria, bullous lichen planus, and bullous LCV, as well as autoimmune bullous diseases such as linear IgA bullous dermatosis, pemphigus vulgaris, pemphigus foliaceus, bullous pemphigoid, and epidermolysis bullosa acquisita. A wide variety of drugs have been implicated as the causative agents for these diverse group of bullous eruptions (Table), but some drugs have been more frequently associated with specific eruptions (eg, vancomycin and linear IgA bullous dermatosis,

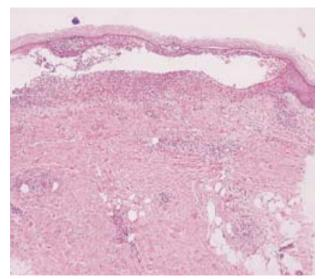

**Figure 3.** Biopsy specimen showing an intraepidermal blister (H&E, original magnification ×50).

sulfonamides and TEN, penicillamine and pemphigus vulgaris). There are no specific tests that may pinpoint a drug as the culprit. Therefore, most reported drug-induced eruptions are based on circumstantial evidence in which there is usually a history of ingestion of the suspected drug with resolution of the eruption when the suspected drug is withdrawn. The patch tests and in vitro tests, such as the lymphocyte transformation test, macrophage migration inhibition, and mast cell degranulation test, may support the association between the eruption and the suspected drug,<sup>3-7</sup> but they do not provide definitive evidence of the connection. A positive rechallenge test with the suspected drug provides more definitive evidence that the drug is the culprit. The potential detrimental outcome to the patient, however, limits the use of the rechallenge test.

The clinical, histopathologic, and, in cases of autoimmune bullous diseases, direct and indirect immunofluorescent characteristics can distinguish the different types of drug-induced bullous eruptions. Clinically, at times, however, the eruptions are difficult to distinguish from one another, especially among widespread bullous EM, fixed drug eruption, TEN, linear IgA bullous dermatosis, and bullous pemphigoid.<sup>8-10</sup> Lyell demonstrated this difficulty in his landmark reports on TEN in which he erroneously included a widespread bullous fixed drug eruption.<sup>11,12</sup> Widespread bullous fixed drug eruption and bullous EM may be particularly difficult to differentiate because both may have similar clinical and histopathologic features.<sup>13-15</sup> Histopathologically, both show an interface vacuolar alteration at the dermo-epidermal junction with variable necrosis of the epidermis. A

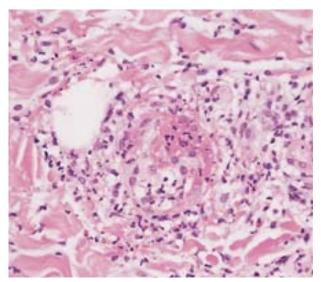

**Figure 4.** Fibrin deposition within a vessel with neutrophils and eosinophils present around the vessel (H&E, original magnification  $\times$ 400).

fixed drug eruption is usually associated with a mixedcell infiltrate of inflammatory cells (ie, with neutrophils and eosinophils), while EM is usually associated with lymphocytes and rarely with eosinophils or neutrophils. In bullous EM, however, the confluent necrosis of the epidermis is chemotactic for neutrophils, and, thus adding to the difficulty in distinguishing it from bullous fixed drug eruption.

Bullous LCV also may be difficult to distinguish clinically from the aforementioned eruptions,<sup>16</sup> but the histopathologic features readily distinguish bullous LCV from the other eruptions. Bullous LCV is a type III hypersensitivity reaction in which immune complex deposition in postcapillary venules results in a destructive inflammatory venulitis. The endothelial injury caused by immune-complex deposition results in activation of the complement cascade, resulting in an influx of inflammatory cells, including eosinophils and neutrophils, which release proteolytic enzymes that damage the vessel walls.<sup>17,18</sup> As the process progresses, leukocytoclasis, fibrinoid necrosis, and fibrin deposition within and around the affected vessels eventuate. Rarely, either an intraepidermal or a subepidermal blister may form, the former due to spongiosis and/or ballooning (intracellular edema) of the epidermis, and the latter due to pronounced edema in the superficial dermis.<sup>19</sup> A subepidermal blister is more commonly encountered in cases of bullous LCV.<sup>20</sup> It is relatively a rare manifestation of LCV with no consistent specific causes or associations attributed to it.

The causes of LCV include various infections, connective tissue diseases, cryoglobulinemia, malignancies, and drugs. In more than half of the cases, a

# Bullous Diseases and Some of the Drugs That Have Been Reported to Induce Them\*

Bullous Diseases	Drugs That Have Been Reported to Induce Them
Bullous fixed drug eruption	Mefenamic acid, paclitaxel, paracetamol (acetaminophen), phenylbutazone, piroxicam, sulfonamides, vinburnine
Bullous lichen planus	Radiocontrast dye
Bullous pemphigoid	Chloroquine, furosemide, penicillamine, penicillins
Cicatricial pemphigoid	Indomethacin, oral practolol, penicillamine, topical pilocarpine
Epidermolysis bullosa acquisita	Furosemide, penicillamine, sulfonamides
Erythema multiforme (bullous and nonbullous)	Furosemide, nonsteroidal anti-inflammatory drugs, penicillins, phenothiazines, phenytoin, sulfonamides, benzothiazides
Leukocytoclastic vasculitis (bullous and nonbullous)	Allopurinol, food additives, naproxen, penicillin, propylthiouracil, phenylbutazone, sulfonamides, benzothiazides
Linear IgA bullous dermatosis	Captopril, diclofenac, lithium, vancomycin
Pemphigus foliaceous	Captopril, nifedipine, penicillamine, rifampin
Pemphigus vulgaris	Captopril, cephalexin, enalapril, penicillamine, penicillin, rifampin
Pseudoporphyria	Furosemide, nalidixic acid, naproxen, piroxicam, tetracycline
Toxic epidermal necrolysis	Allopurinol, aminopenicillins, phenobarbital, phenylbuta- zone, phenytoin, sulfonamides

\*For further information, consult *Clinic Dermatol.* 1993;11(4).

cause cannot be established.<sup>2</sup> Although NSAIDs have been reported as one of the classes of drugs to cause LCV, the more common adverse skin reactions to NSAIDs are pruritus, morbilliform erythematous eruption, urticaria, and photosensitivity.<sup>21,22</sup> More serious adverse reactions, such as Stevens-Johnson syndrome and TEN, are very rare, but they have been documented, especially with phenylbutazone, piroxicam olamine, sulindac, tolmetin, and zomepirac sodium.<sup>23,24</sup> Among the NSAIDs, aspirin, phenylbutazone, piroxicam olamine, sulindac, and zomepirac sodium are more commonly involved in adverse skin reactions.<sup>25</sup> Ibuprofen, on the other hand, has the second lowest incidence of causing adverse skin reactions among the NSAIDs after indomethacin.<sup>26</sup>

the more common adverse skin reactions that occur with ibuprofen use are morbilliform eruption, angioedema/urticaria, and photosensitivity, with rare reports of fixed drug eruption, and TEN.<sup>25,26</sup> In addition, a bullous eruption resembling bullous pemphigoid has been reported.<sup>27</sup> Vasculitis, specifically LCV due to ibuprofen, is rare with only 7 known cases worldwide.<sup>28</sup> Inadvertent ingestion of ibuprofen in this patient, who had a history of prior sensitization, resulted in a dramatic eruption of bullous LCV. Despite widespread involvement of the skin, there was no clinical evidence of visceral organ involvement

Believed to be a safe and reliable drug, ibuprofen is one of the most frequently used NSAIDs for pain and

inflammatory diseases.<sup>25</sup> Similiar to other NSAIDs,

in this patient. Oral steroid resulted in a prompt resolution of the eruption and symptoms. Prior sensitization may have accounted for the acute accelerated blistering eruption in this patient.

### REFERENCES

- Ackerman AB, Kerl H, Sanchez, J, et al. Allergic (leukocytoclastic) vasculitis. In: Ackerman AB, Kerl H, Sanchez J, et al. A Clinical Atlas of 101 Common Skin Diseases With Histopathologic Correlation. New York, NY: Ardor Scribendi Ltd, 2000;28-34.
- Lotti T, Ghersetich I, Comacchi C, et al. Cutaneous smallvessel vasculitis. J Am Acad Dermatol. 1998;39:667-687.
- Gebhardt M, Wollina U. Allergy testing in serious cutaneous drug reactions—harmful or beneficial? Contact Dermatitis. 1997;37:282-285.
- 4. Smith SG Jr. Vasculitis. J Dermatol. 1995;22:812-822.
- 5. Hertl M. Merk HF. Lymphocyte activation in cutaneous drug reactions. *J Invest Dermatol.* 1995;105:95S-98S.
- 6. Wolf R, Ophir J, Elman M, et al. Atenolol-induced cutaneous vasculitis. *Cutis*. 1989;43:231-233.
- Halevy S, Grunwald MH, Sandbank M, et al. Macrophage migration inhibition factor in drug eruptions. *Arch Derma*tol. 1990;126:48-51.
- 8. Tonev S, Vasileva S, Kadurina M. Depot sulfonamid associated linear IgA bullous dermatosis with erythema multiforme-like clinical features. *J Eur Acad Dermatol Venereol.* 1998;11:165-168.
- 9. Alcaly J, David M, Ingber A, et al. Bullous pemphigoid mimicking bullous erythema multiforme: an untoward side effect of penicillins. *J Am Acad Dermatol.* 1988;18:345-349.
- Baird BJ, De Villez RL. Widespread bullous fixed drug eruption mimicking toxic epidermal necrolysis. *Int J Dermatol.* 1988;27:170-174.
- 11. Lyell A. Toxic epidermal necrolysis. Br J Dermatol. 1956; 68:355-361.
- 12. Lyell A. Requiem for toxic epidermal necrolysis. Br J Dermatol. 1990;122:837-838.
- Sowden JM, Smith AG. Multifocal fixed drug eruption mimicking erythema multiforme. *Clin Exp Dermatol.* 1990; 15:387-388.
- 14. Inserra DW, Camisa C. Erythema multiforme-like fixed drug eruption. *Cutis*. 1989;44:223-225.

- Ackerman AB, Chongchitnant N, Sanchez J, et al. Fixed drug eruptions. In: Ackerman AB, Chongchitnant N, Sanchez J, et al. *Histologic Diagnosis of Inflammatory Skin Diseases: An Algorithmic Method Based on Pattern Analysis*. 2nd ed. Baltimore, MD: Williams and Wilkins; 1997; 319-320.
- Gammon WR, Wheeler CE Jr. Urticarial vasculitis: review of a case and review of the literature. *Arch Dermatol.* 1979; 115:76-80.
- Witort-Serraglini E, Del Rosso M, Lotti TM, et al. Endothelial injury in vaculitides. *Clin Dermatol.* 1999;17: 587-590.
- Claudy A. Pathogenesis of leukocytoclastic vasculitis. Eur J Dermatol. 1998;8:75-79.
- Ackerman AB, Chongchitnant N, Sanchez J, et al. Leukocytoclastic vasculitis. In: Ackerman AB, Chongchitnant N, Sanchez J, et al. *Histologic Diagnosis of Inflammatory Skin Diseases: An Algorithmic Method Based on Pattern Analysis*. 2nd ed. Baltimore, MD: Williams and Wilkins; 1997; 485-498.
- 20. Hautmann G, Campanile G, Lotti T. The many faces of cutaneous vasculitis. *Clin Dermatol.* 1999;17:515-531.
- 21. Roujeau JC. Clinical aspects of skin reactions to NSAIDs. *Scand J Rheumatol.* 1987;65:131-134.
- 22. Szczeklik A. Adverse reactions to aspirin and nonsteroidal anti-inflammatory drugs. Ann Allergy. 1987;59:113-118.
- 23. Bigby M. Nonsteroidal anti-inflammmtory drug reactions. Semin Dermatol. 1989;8:182-186.
- 24. Stern RS, Bigby M. An expanded profile of cutaneous reactions to nonsteroidal anti-inflammatory drugs: reports to a specialty-based system for spontaneous reporting of adverse reactions to drugs. JAMA. 1984;252:1433-1437.
- 25. Bigby M, Stern R. Cutaneous reactions to nonsteroidal anti-inflammatory drugs. J Am Acad Dermatol. 1985;12: 866-876.
- 26. Halpern SM: Cutaneous toxicity of ibuprofen. Arch Dermatol. 1994;130:259-260.
- 27. Laing VB, Sherertz EF, Flowers FP. Pemphigoid-like bullous eruption related to ibuprofen. *J Am Acad Dermatol.* 1988; 19:91-94.
- Peters F, Maessen-Visch B, Kho L. Leukocytoclastic vasculitis induced by a nonsteroidal antiinflammatory drug. J *Rheumatol.* 1996;23:2008-2009.

#### DISCLAIMER

The opinions expressed herein are those of the authors and do not necessarily represent the views of the sponsor or its publisher. Please review complete prescribing information of specific drugs or combination of drugs, including indications, contraindications, warnings, and adverse effects before administering pharmacologic therapy to patients.

#### FACULTY DISCLOSURE

The Faculty Disclosure Policy of the College of Medicine requires that faculty participating in a CME activity disclose to the audience any relationship with a pharmaceutical or equipment company that might pose a potential, apparent, or real conflict of interest with regard to their contribution to the program. It is required by the Accreditation Council for Continuing Medical Education that each author of a CME article disclose to the participants any discussion of an unlabeled use of a commercial product or device or an investigational use not yet approved by the Food and Drug Administration. Ms. Davidson and Drs. Ringpfeil and Lee report no conflict of interest. Dr. Fisher reports no conflict of interest.