# Small Vessel Vasculitis Associated With Cocaine Use

William Rietkerk, MD; Fredrick Pereira, MD; Jennifer Poste, MD

We report a case of cocaine-induced small vessel vasculitis in a 51-year-old woman. We postulate that levamisole, an adulterant of cocaine, likely is the cause of this increase in cocaine-induced vasculitis. Based on a literature review, we suggest some helpful tests to differentiate cocaine-induced vasculitis from true autoimmune vasculitis in the setting of midline destructive nasal lesions.

Cutis. 2013:91:21-24.

representative lesion showed fibrinoid necrosis and thrombosis of small- to medium-sized blood vessels, neutrophilic infiltration in and around blood vessel walls, and karyorrhexis (Figure 2). Laboratory investigation showed cocaine and barbiturate metabolites in the urine. Other positive findings included

ocaine use has been reported in association with vasculitis, retiform purpura, and antineutrophil cytoplasmic antibodies (ANCAs).<sup>1-3</sup> We report a case of cocaine-induced small vessel vasculitis in a 51-year-old woman. This case serves as an example of an emerging and dangerous complication of cocaine use.

# **Case Report**

A 51-year-old woman presented to the emergency department with a 2-month history of joint pain and extensive retiform purpura. She denied trauma, foreign travel, wilderness trips, and exposure to ticks. The patient currently was not taking prescription or over-the-counter medications; however, she did admit to intermittent intranasal cocaine use for the last 15 years. Physical examination revealed multiple purpuric plaques on the breasts, cheeks, thighs, and left leg that were several centimeters in diameter, as well as bogginess and erythema of the nasal cavity and a small erosion on the right nasal septum (Figure 1). The plaques were associated with central necrosis and bulla formation. Biopsy of a

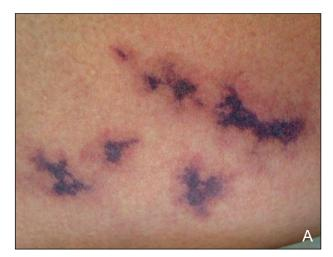

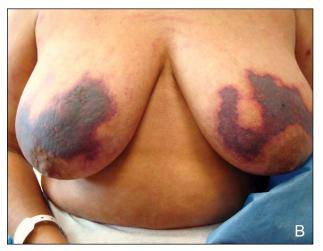

**Figure 1.** Retiform lesions on the right thigh (A) and breasts (B).

Drs. Rietkerk and Pereira are from New York Medical College, Valhalla. Dr. Poste is from Sound Shore Medical Center, New Rochelle, New York.

The authors report no conflict of interest.

Correspondence: William Rietkerk, MD, 1901 1st Ave, Room 1206, New York, NY 10029 (billrietkerk@gmail.com).

WWW.CUTIS.COM VOLUME 91, JANUARY 2013 21

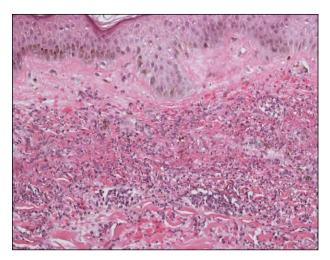

**Figure 2.** Histologic section of a representative lesion showing neutrophils, abundant karyorrhexis, and perivascular fibrin around superficial blood vessels (H&E, original magnification ×40).

the presence of perinuclear ANCA, anticardiolipin antibody, and heparin-induced thrombocytopenia antibody. The patient was admitted as an inpatient and was administered morphine for pain control. Lesions were debrided and covered with hydrocolloid dressings. The lesions healed within 4 weeks with residual scarring and postinflammatory hypopigmentation. The patient again presented to the emergency department 3 months after the initial episode with retiform purpura of both thighs. Laboratory investigation showed cocaine metabolites in the urine and the presence of perinuclear ANCA and anticardiolipin antibody in the serum. She left the hospital against medical advice and has been lost to follow-up.

### Comment

Retiform purpura with associated small vessel vasculitis is a serious complication of cocaine use that is increasing in incidence throughout the United States. Awareness of this complication by physicians can lead to earlier diagnosis and institution of therapy. Although cocaine has been used for decades and cocaine itself has been reported to cause vasculitis, there has been a dramatic increase in the number of reports of cocaine-induced vasculitis in recent years, <sup>1-3</sup> perhaps because at least 35% of the cocaine imported from South America to the United States and Canada is adulterated with levamisole. <sup>4-8</sup>

Levamisole is an anthelmintic medication commonly used in veterinary practice. Because of its immunomodulatory effects, the drug also has been used in humans as an adjuvant treatment of breast and colon cancers and for the treatment of childhood glomerulonephritis. 9,10 Levamisole's immunomodulatory

effects are thought to be related to its ability to alter activation and maturation of monocytes and T cells. <sup>11</sup> In addition to its immunologic effects, levamisole also affects the central nervous system. It has the ability to increase dopamine levels in euphoric centers of the brain and alter catecholamine levels in synapses. <sup>5,7,12</sup> Both of these pharmacologic actions are thought to enhance the action of cocaine.

Levamisole is a known cause of neutropenia, agranulocytosis, and vasculitis.3,6,7,13 Levamisoleassociated vasculitis was first reported by Macfarlane and Bacon<sup>14</sup> and Scheinberg et al<sup>15</sup> in 1978. Macfarlane and Bacon<sup>14</sup> reported a case of a 65-yearold woman with rheumatoid arthritis who developed a widespread rash with livedo pattern, predominantly on her arms and legs after 2 months of treatment with levamisole. A biopsy of a typical lesion showed leukocytoclastic vasculitis.<sup>14</sup> Similarly, Scheinberg et al<sup>15</sup> reported a case of a 58-year-old woman with breast cancer who developed a rash and a fever after 3 months of treatment with levamisole. Her rash was clinically consistent with necrotizing vasculitis, and a biopsy of a representative lesion showed leukocytoclastic vasculitis.<sup>15</sup> Laux-End et al<sup>16</sup> reported a case of an 11-year-old girl with nephrotic syndrome who developed a nonpalpable purpuric rash with a livedo pattern on the face, arms, and breasts after more than 3 years of intermittent use of levamisole. A biopsy was not performed; however, ANCA levels were elevated and the rash subsided after discontinuation of levamisole. 16 Menni et al 17 reported a case of a 10-yearold child with nephrotic syndrome who developed bullous hemorrhagic lesions on both earlobes after 1.5 years of treatment with levamisole. A biopsy of one lesion was consistent with small-, medium-, and large-vessel vasculitis. Rongioletti et al<sup>18</sup> reported 5 cases of purpura of the ears and associated vasculitis in children undergoing treatment with levamisole.

Numerous articles have presented cases of retiform purpura, purpuric rashes with a livedo pattern, or necrotizing purpuric lesions in patients who used cocaine that was contaminated with levamisole. 1,6,8,19 It is important to note that the cocaine-abusing patients who presented to Bradford et al<sup>20</sup> and Buchanan et al<sup>8</sup> with purpuric necrotic earlobe lesions showed virtually identical clinical and histologic features as the medical patients reported by Menni et al<sup>17</sup> and Rongioletti et al. 18

Cocaine snorting is a known cause of midline destructive lesions of the nose and nasal structures and also is associated with the development of ANCAs. <sup>1-3,21</sup> If a patient presents with midline destructive nasal lesions, the physician must consider natural killer cell lymphoma; advanced basal cell or squamous cell carcinomas; an infectious process such

22 CUTIS® WWW.CUTIS.COM

as tertiary syphilis, leishmaniasis, rhinoscleroma, or lupus vulgaris; and Wegener granulomatosis (WG) in the differential diagnosis.

The presence of ANCAs is suggestive but by no means pathognomonic of a diagnosis of WG or any other form of vasculitis. The criteria for a diagnosis of WG include biopsy-proven necrotizing as well as granulomatous vasculitis of the upper or lower respiratory tracts, kidneys, or skin.<sup>22</sup> Typically, WG is associated with elevated cytoplasmic ANCAs with antiproteinase 3 specificity, whereas cocaine use often is associated with elevated human neutrophil elastase (HNE).<sup>1,2</sup> Patients with WG usually are negative for HNE.<sup>2</sup> The presence of ANCAs in cocaine users may be a secondary phenomenon resulting from ischemic damage to nasal mucosa and proliferation of Staphylococcus aureus.<sup>23</sup> Damage may not necessarily be grossly visible, but it may be enough to trigger development of ANCAs.

In the presence of midline destructive lesions and positive ANCAs, urine should be tested for cocaine metabolites because patients often do not admit to cocaine use. In addition, ANCAs binding to HNE frequently are found in cocaine-induced midline destructive nasal lesions but not in WG, <sup>2,3</sup> which may serve as a diagnostic marker separating the 2 conditions.<sup>3</sup> Human neutrophil elastase ANCAs do not appear to be pathogenic.<sup>24</sup>

## Conclusion

Vasculitis associated with cocaine use is a growing problem. Duflou et al<sup>25</sup> reported a fatal outcome from use of cocaine that was contaminated with levamisole. The paucity of reports of vasculitis in cocaine users as well as the substantial number of prior reports of levamisole-induced vasculitis complicating its medical use suggest that levamisole and not cocaine is the cause of this phenomenon. The presence of ANCAs in vasculitis and destructive nasal lesions does not necessarily indicate WG. Often, ANCAs can be secondary effects of cocaine use and are not necessarily pathogenic. Furthermore, the presence of HNE ANCAs, which are common in cocaine users, may help differentiate the 2 conditions.

### REFERENCES

- Neynaber S, Mistry-Burchardi N, Rust C, et al. PR3-ANCA-positive necrotizing multi-organ vasculitis following cocaine abuse. Acta Dermatol Venereol. 2008;88:594-596.
- Trimarchi M, Gregorini G, Facchetti F, et al. Cocaineinduced midline destructive lesions: clinical, radiographic, histopathologic, and serologic features and their differentiation from Wegener granulomatosis. *Medicine (Baltimore)*. 2001;80:391-404.

- Wiesner O, Russell KA, Lee AS, et al. Antineutrophil cytoplasmic antibodies reacting with human neutrophil elastase as a diagnostic marker for cocaine-induced midline destructive lesions but not autoimmune vasculitis. Arthritis Rheum. 2004;50:2954-2965.
- Centers for Disease Control and Prevention (CDC). Agranulocytosis associated with cocaine use—four states, March 2008–November 2009. MMWR Morb Mortal Wkly Rep. 2009;58:1381-1385.
- Zhu NY, Legatt DF, Turner AR. Agranulocytosis after consumption of cocaine adulterated with levamisole [published online ahead of print January 19, 2009]. Ann Intern Med. 2009;150:287-289.
- Buchanan JA, Oyer RJ, Patel NR, et al. A confirmed case of agranulocytosis after use of cocaine contaminated with levamisole. J Med Toxicol. 2010;6:160-164.
- 7. Knowles L, Buxton JA, Skuridina N, et al. Levamisole tainted cocaine causing severe neutropenia in Alberta and British Columbia. *Harm Reduct J.* 2009;6:30.
- 8. Buchanan JA, Vogel JA, Eberhardt AM. Levamisole-induced occlusive necrotizing vasculitis of the ears after use of cocaine contaminated with levamisole. *J Med Toxicol*. 2011;7:83-84.
- Bagga A, Ali U, Banerjee S, et al; for the Indian Pediatric Nephrology Group; Indian Academy of Pediatrics. Management of steroid sensitive nephrotic syndrome: revised guidelines. *Indian Pediatr.* 2008;45:203-214.
- Moertel CG, Fleming TR, Macdonald JS, et al. Intergroup study of fluorouracil plus levamisole as adjuvant therapy for stage II/Dukes' B2 colon cancer. J Clin Oncol. 1995;13:2936-2943.
- 11. Chen LY, Lin YL, Chiang BL. Levamisole enhances immune response by affecting the activation and maturation of human monocyte-derived dendritic cells [published online ahead of print November 14, 2007]. Clin Exp Immunol. 2008;151:174-181.
- 12. Wiens MO, Son WK, Ross C, et al. Cases: cocaine adulterant linked to neutropenia [published online ahead of print December 7, 2009]. CMAJ. 2010;182:57-59.
- 13. Czuchlewski DR, Brackney M, Ewers C, et al. Clinicopathologic features of agranulocytosis in the setting of levamisole-tainted cocaine. *Am J Clin Pathol.* 2010;133: 466-472.
- 14. Macfarlane DG, Bacon PA. Levamisole-induced vasculitis due to circulating immune complexes. *Br Med J*. 1978;1:407-408.
- 15. Scheinberg MA, Bezerra JB, Almeida FA, et al. Cutaneous necrotising vasculitis induced by levamisole. *Br Med J*. 1978;1:408.
- 16. Laux-End R, Inaebnit D, Gerber HA, et al. Vasculitis associated with levamisole and circulating autoantibodies. *Arch Dis Child.* 1996;75:355-356.
- 17. Menni S, Pistritto G, Gianotti R, et al. Ear lobe bilateral necrosis by levamisole-induced occlusive vasculitis in a pediatric patient. *Pediatr Dermatol*. 1997;14:477-479.

# Cocaine-Induced Vasculitis

- 18. Rongioletti F, Ghio L, Ginevri F, et al. Purpura of the ears: a distinctive vasculopathy with circulating autoantibodies complicating long-term treatment with levamisole in children. *Br J Dermatol.* 1999;140:948-951.
- Waller JM, Feramisco JD, Alberta-Wszolek L, et al. Cocaine-associated retiform purpura and neutropenia: is levamisole the culprit? [published online ahead of print March 20, 2010]. J Am Acad Dermatol. 2010;63:530-535.
- Bradford M, Rosenberg B, Moreno J, et al. Bilateral necrosis of earlobes and cheeks: another complication of cocaine contaminated with levamisole. *Ann Intern Med.* 2010;152:758-759.
- 21. Friedman DR, Wolfsthal SD. Cocaine-induced pseudovasculitis. *Mayo Clin Proc.* 2005;80:671-673.
- 22. Jayne D. The diagnosis of vasculitis. Best Pract Res Clin Rheumatol. 2009;23:445-453.
- 23. Simsek S, de Vries XH, Jol JA, et al. Sino-nasal bony and cartilaginous destruction associated with cocaine abuse, *S. aureus* and antineutrophil cytoplasmic antibodies. *Neth J Med.* 2006;64:248-251.
- Peikert T, Finkielman JD, Hummel AM, et al. Functional characterization of antineutrophil cytoplasmic antibodies in patients with cocaine-induced midline destructive lesions. Arthritis Rheum. 2008;58: 1546-1551.
- 25. Duflou JA, Brouwer IG, Darke S. Levamisole as an adulterant in a cocaine overdose fatality. *Med J Aust.* 2010;192:724.

24 CUTIS®