NEW RESEARCH FINDINGS THAT ARE CHANGING CLINICAL PRACTICE

## **Clear choices in managing epidermal tinea infections**

## Brian Thomas, MD

Medical Department, Commander Naval Coastal Warfare Group One

## Practice recommendations

- Potassium hydroxide preparation should be used as an aid to diagnosis for all erythrosquamous lesions (B).
- Fungal culture should be used in cases in which history, physical examination, and potassium hydroxide preparation fail to clearly exclude a diagnosis of tinea (B).
- Short-duration topical therapy with terbinafine, naftifine, and butenafine is efficacious for most epidermal tinea infections (A).
- Oral antifungal agents are important in the treatment of tinea infections that are widespread, fail to respond to topical treatment, involve the thick stratum corneum of the soles and palms, or occur in immunosuppressed patients.
- Short courses of oral itraconazole and terbinafine are safe and effective in treating tinea infections (A).

Correspondence: Brian Thomas, MD, NOLF-IB, Bldg 184, Box 357140, San Diego, Ca 92135. E-mail: brian.c.thomas@navy.mil. hough findings on history and physical examination are sometimes sufficient to make a diagnosis of tinea infection, a potassium hydroxide (KOH) study usually is required for confirmation. Even the KOH study can be misleading, however, if a patient recently self-administered a topical antifungal agent. This article describes the varying appearance of tinea infections according to their anatomic location, and outlines a careful work-up.

Highly effective and affordable over-thecounter medications have proliferated, and short-course therapy is available. Based on systematic reviews of randomized, controlled studies, it is possible to recommend specific first-line therapies for tinea infections.

## MANIFESTATIONS OF TINEA INFECTION

Clinical manifestations of tinea vary with anatomic location, duration of infection, and pathogen (see page 856). In general, zoophilic dermatophytes evoke a more vigorous host response than the anthropophilic species.<sup>5</sup> Shared features of many dermatophyte infections include erythema, scaling, pruritus, ring formation, and central clearing of lesions. **Table 1** reviews published data on the diagnostic value of selected clinical signs in suspected tinea infection.<sup>6</sup>

#### Tinea pedis

Tinea of the foot may manifest as interdigital, plantar, or acute vesicular disease. Toe webs

TABLE 1							
Diagnostic value of selected signs and symptoms in tinea infection							
Sign/symptom	Sensitivity	Specificity	PV+	PV-	LR+	LR–	
Scaling	77%	20%	17%	80%	0.96	1.15	
Erythema	69%	31%	18%	83%	1.00	1.00	
Pruritus	54%	40%	16%	80%	0.90	1.15	
Central clearing	42%	65%	20%	84%	1.20	0.89	
Concentric rings	27%	80%	23%	84%	1.35	0.91	
Maceration	27%	84%	26%	84%	1.69	0.87	

Note: Signs and symptoms were compiled by 27 general practitioners prior to submission of skin for fungal culture. Specimens were taken from 148 consecutive patients with erythematosquamous lesions of glabrous skin. Culture results were considered the gold standard.

PV+, positive predictive value; PV-, negative predictive value; LR+, positive likelihood ratio; LR-, negative likelihood ratio.

Adapted from Lousbergh et al, *Fam Pract* 1999; 16:611–615.<sup>6</sup> Level of evidence=2b. For an explanation of levels of evidence, see page 865.

and soles of the feet are the sites most commonly affected. Tinea pedis occurs most commonly in postpubertal adolescents and adults, but may be seen in children.<sup>7</sup>

With interdigital infection, toe webs may become scaly, pruritic, and fissured. Interaction of bacteria and infecting dermatophytes may lead to a white, soggy maceration.<sup>8</sup> Extension from the web space to the dorsal or plantar surface commonly occurs.

In chronic plantar or moccasin-type tinea pedis, the entire surface of the sole may be covered with fine, white scale and may assume a hyperkeratotic appearance. Chronic web infection may lead to acute inflammation characterized by vesicles, pustules, and bullae over the sole or the dorsum of the foot.<sup>5</sup>

**Differential diagnosis.** The differential diagnosis includes dry skin, pitted keratolysis, erythrasma, and contact dermatitis. Some conditions may appear very similar to tinea pedis, increasing the importance of KOH prep and fungal culture.

Tinea pedis may be distinguished from

erythrasma by lack of bright coral appearance when examined with a Wood's lamp. Tinea pedis infections also lack the well-demarcated erosions, or pits, of pitted keratolysis. Evidence of concurrent onychomycosis should increase the suspicion that tinea pedis is the correct diagnosis.

#### Tinea manuum

Tinea of the hand is usually analogous to moccasin-type tinea pedis. The palm appears hyperkeratotic and has very fine white scale that emphasizes the normal lines of the hand. Tinea of the dorsal surface of the hand usually occurs in the classic ringworm pattern. Tinea manuum is often seen in association with tinea pedis and onychomycosis. Many clinicians are familiar with the "one hand, two feet" syndrome, in which the palmar surfaces of both feet and one hand are infected (Figure 1).<sup>9</sup> Onychomycosis often occurs in association with this presentation of tinea.

**Differential diagnosis.** The pattern of tinea manuum may be confused with those of eczema, contact dermatitis, palmar psoriasis, or even



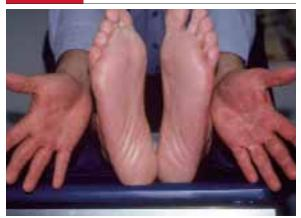

The common "1 hand, 2 feet" syndrome of tinea pedis. This syndrome usually requires systemic therapy.

normal, rough hands. Unilateral involvement, presence of fingernail onychomycosis, lack of history indicating irritant or allergen exposure, and absence of psoriatic nail changes should increase the suspicion of palmar tinea manuum.

#### Tinea cruris

Tinea of the groin is most common in adult males and is promoted by a warm, moist environment. Tinea cruris begins in the crural fold and spreads onto the thigh. The interior portion of the lesion is usually erythematous or slightly brown in lightskinned individuals. The leading edge often advances in a sharply demarcated semicircle with a raised, slightly scaling border. The lesion is most often bilateral, sparing the skin of the scrotum. Pruritus is common and increases as sweat macerates the irritated skin.

**Differential diagnosis.** Candidiasis, intertrigo, and erythrasma can cause similar lesions. It is helpful to recall that candidiasis may involve the scrotum and penis while tinea cruris does so rarely. An additional helpful feature is the characteristic bright coral appearance of erythrasma when examined with a Wood's lamp, absent in cases of tinea cruris.

#### Tinea corporis and tinea faciale

Tinea infections of the face and body begin as flat, scaly, and often pruritic macules that subsequent-

FIGURE 2 Tinea corporis

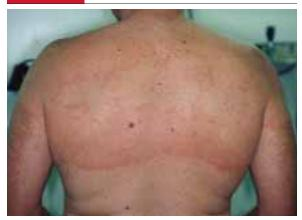

Widespread tinea corporis. This patient would not be a candidate for topical treatment.

ly develop a raised border and begin to spread radially. As the ring expands, the central portion of the lesion often clears. This pattern leads to the formation of irregular circles that gives tinea corporis its common name, ringworm (**Figure 2**).

Tinea faciale is less common, but generally has a similar appearance with central clearing of lesions. Tinea faciale may not always exhibit the sharply demarcated border of tinea corporis.

**Differential diagnosis.** Eczema, impetigo, early pityriasis rosea, and localized psoriasis can mimic tinea corporis. History of exposure to persons or animals (typically house pets) with known ringworm should increase suspicion of tinea corporis. Current or past evidence of psoriasis or eczema should broaden the differential to include atypical presentations of these diseases.

## DIAGNOSING TINEA: HISTORY AND EXAM NOT ENOUGH

In some cases, findings on history and physical evaluation are so characteristic of tinea that they alone may allow the clinician to make a firm diagnosis. However, studies have shown that relying upon history and physical examination may result in a many missed diagnoses.<sup>6</sup> Accordingly, consider tinea in all instances of papulosquamous skin disease and follow up appropriately. **Figure 3** presents a simple

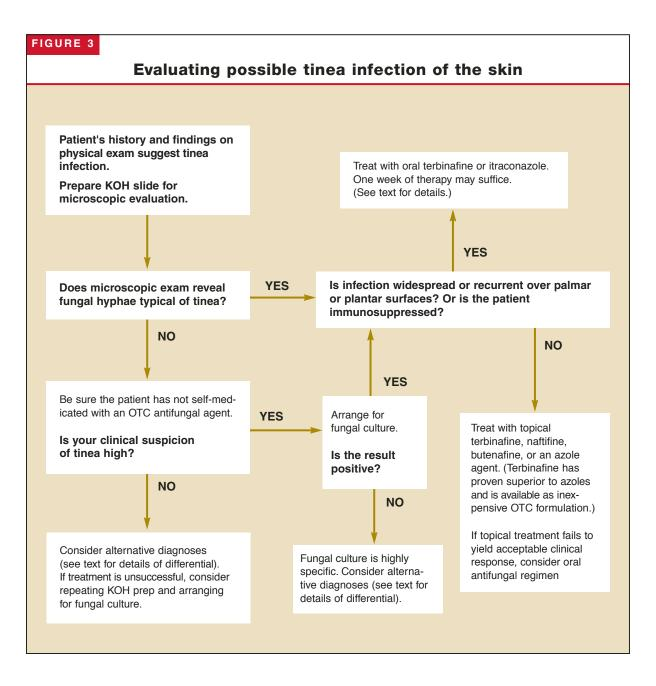

algorithm for diagnosis and treatment of suspected tinea infection.

#### **KOH** preparation

An important adjunct in diagnosing tinea is the office-based KOH wet mount preparation (**Figure 4**), permitting direct visualization of fungal hyphae in keratinized material of the stratum corneum. Detailed protocols for preparation and interpretation of the KOH slide for diagnosis of dermatophytosis are well described in many other sources.  $^{\scriptscriptstyle 10}$ 

#### PERFORMING THE TEST

The slide is prepared by combining skin scrapings from the leading edge of a lesion with a small amount of 20% potassium hydroxide. A cover slip is applied and the slide is gently heated prior to microscopy examination under high power.

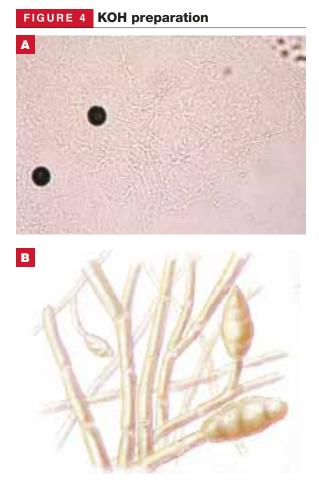

Potassium hydroxide dissolves epithelial cells to reveal hyphae (A), with their characteristic branching pattern (B). To increase the likelihood of detecting hyphae on microscopic exam of skin scrapings, begin with low light and low power. If fungal elements are detected, increase magnification to confirm the diagnosis. If fungal elements are not detected, yet clinical suspicion of tinea is high, consider arranging for a fungal culture.

**Table 2** summarizes the utility of clinical diagnosis and KOH preparation in diagnosis of tinea infection. History and physical examination should be combined with KOH preparation when making the diagnosis of epidermal dermatophyte infection (strength of recommendation [SOR]=**B**).<sup>6</sup> (For an explanation of evidence ratings, see page 865.)

#### 

Though a rapid and inexpensive test, the KOH preparation has limitations. Some physicians

have little experience interpreting KOH preparations, thus reducing the value of the test. Some patients with clinically significant tinea infections may be using over-the-counter topical antifungal medications, thus reducing the likelihood that fungal hyphae will be visualized at the office visit.

In cases where clinical suspicion of tinea infection is high, and the result of a KOH prep is negative, tissue should be submitted for fungal culture. Fungal culture is not typically available in the primary care office setting and usually requires submission of the sample to a reference or hospital laboratory.

#### Dermatophyte test medium

Dermatophyte test medium may be prepared and used in the office. It is mixed with a phenol indicator that turns red on exposure to alkaline metabolites of fungal growth. This medium is sensitive and usually exhibits color change within one week.<sup>11</sup> Most primary care offices do not use dermatophyte test medium, however, because of its short shelf life and because the Clinical Laboratory Improvement Amendments classification requires that this test be performed by qualified laboratory personnel.

## TREATMENT: TOPICAL AND ORAL AGENTS

Treatment of tinea infections may rely on antifungal medications singly or in combination. Antifungal agents are classified by their chemical structure—imidazoles, allylamines, benzylamines, and others—and act by different mechanisms to limit the availability of ergosterol, an essential component for normal function of fungal cell membranes.

Most tinea infections may be treated with topical agents alone. Oral therapy is required most often for:

- hyperkeratotic areas as on the palms or soles
- widespread or extensive infection
- immunocompromised patients

TABLE 2Diagnostic value of clinical diagnosis and KOH prep in tinea infection							
Test	Quality	Sensitivity	Specificity	PV+	PV-	LR+	LR–
a. Clinical diagnosis6	2b	81%	45%	24	92%	1.47	0.42
b. KOH prep <sup>50</sup>	2b	88%	95%	73%	98%	17.6	0.13
c. KOH prep⁵¹	2b	77%	62%	59%	79%	2.02	0.37

a. The clinical diagnosis set was compiled by 27 general practitioners prior to submission of skin for fungal culture. Specimens were taken from consecutive patients with erythrosquamous lesions. Culture results were considered the gold standard. Study quality=2b.
b/c. Both studies of KOH preps were open analyses of patients with suspicious lesions. Paired fungal culture was initiated simultaneously with

KOH prep and was considered the gold standard. Study quality=2b. For an explanation of levels of evidence, see page 865.

- persons intolerant of topical therapy
- failure of topical therapy
- chronic infection

Efforts to educate patients in proper hygiene and infection control may help. Specifically, remind patients that risk of tinea cruris and tinea pedis may be reduced if they wear nonocclusive footwear, use only clean and dry socks and undergarments, wear shower shoes, and apply absorbent powders. Eradication of fungal nail infections may help in controlling tinea pedis and tinea manuum. Caution in making contact with animals or people that have known tinea infections may reduce the incidence of tinea corporis.

#### **Topical therapy**

Topical antifungal agents are widely available in both prescription and over-the-counter forms. Preference of a specific agent may be difficult due to the limited number of head-to-head comparisons among these drugs. When recommending or prescribing an agent, consider efficacy, dosing regimen, cost, formulation, and availability. The most important topical antifungal agents are divided into 2 major classes—imidazoles and allylamines—although other agents are also used. **Table 3** provides information on commonly used topical antifungal agents.

Imidazoles. Imidazoles are widely available

as over-the-counter and prescription forms. Topical members of this class are clotrimazole, miconazole, econazole, ketoconazole, oxiconazole, and sulconazole. Miconazole and clotrimazole are available without a prescription. As a class, imidazoles are primarily fungistatic and are generally well-tolerated.<sup>12</sup> Metaanalysis has failed to reveal significant differences in efficacy among members of this class.<sup>13</sup> Imidazoles are efficacious with a pooled relative risk of failure to cure of 0.38 at 6 weeks after the initiation of therapy for tinea pedis (level of evidence [LOE]=1a).<sup>13</sup>

Current guidelines recommend twice-daily application for clotrimazole, miconazole, and econazole; ketoconazole, oxiconazole, and sulconazole may be applied once daily.<sup>14</sup> When using imidazoles, usually prescribe a 2-week course for tinea cruris or tinea corporis, and a 4-week course for tinea pedis.<sup>15</sup> In cases of inflammatory dermatophytosis, a combination containing clotrimazole and agent the corticosteroid betamethasone dipropionate may be used for a short initial period (LOE=4).<sup>16</sup> Many experts recommend that combination steroid agents be used with caution, for no more than a few days, and with a plan for short-term follow-up.

**Allylamines.** A second, newer group of antifungal agents are the allylamines. Topical allylamines, including terbinafine and naftifine,

# Tinea: A widespread, wide-spreading infection

Tinea infections are among the most common of all skin diseases. They are caused by dermatophytic fungi that digest keratin in the cells of the stratum corneum. Tinea infections are typically named according to the affected anatomic region: tinea corporis for the body, tinea pedis for the feet, tinea cruris for the groin, and so on.

The true prevalence of tinea is difficult to ascertain because many people self-treat or live with chronic infection. Approximately 8.6 million office visits occur each year for tinea infections. Family or general practitioners handle more than 35% of these visits. The estimated cost of office visits plus prescribed medications for cutaneous fungal infections for the 4-year period from 1990 to 1994 is just over \$1 billion.<sup>1</sup> Tinea infections occur in all age groups and in both genders; however, males have a higher incidence of tinea pedis and tinea cruris.

**Dermatophytes affecting humans** are from the genera Trichophyton, Microsporum, and Epidermophyton. Dermatophytes, which are ubiquitous in the environment, are categorized as geophilic, zoophilic, or anthropophilic according to their ecologic reservoir. Surveys of dermatophytes isolated from human patients in the United States from 1993 to 1995 indicate *T tonsurans* (44.9%), *T rubrum* (41.3%), *T mentagrophytes* (8.5%), and *M canis* (3.3%) are the most commonly encountered pathogens.<sup>2</sup>

The basic pathophysiology of tinea infection is inoculation of keratinized skin by dermatophytic fungi followed by release of keratinases and proteolytic enzymes. Symptoms follow as a result of host immune and epidermal response.<sup>3</sup> Host factors, such as immunocompromised state and genetic susceptibility, play a role in infection. Warm temperature, moisture, and occlusion encourage dermatophyte growth.<sup>4</sup> are generally considered fungicidal. Terbinafine has recently been made available over-thecounter as 1% cream and 1% solution, while naftifine remains a prescription medication. Both agents are efficacious, with cure rates for dermatomycosis greater than 75%.<sup>17,18</sup> Naftifine and terbinafine have exhibited long periods of activity in the skin and are therefore administered only once a day.<sup>19</sup> Additionally, terbinafine has been shown effective in treating superficial mycoses in much shorter courses than typically required for imidazoles.<sup>20</sup>

In a systematic review of available randomized controlled trials, allylamines were found to be more efficacious than imidazoles in treating tinea pedis (LOE=1a).<sup>13</sup> Terbinafine has also been compared with imidazoles for treatment of tinea cruris and tinea corporis and found to be significantly more effective (LOE=1b).<sup>21</sup>

Previous pharmacoeconomic analyses of imidazole versus allylamine topical therapy for dermatophyte infection have presented conflicting conclusions, with some reporting that the greater cost of allylamine agents outweighs their slightly greater efficacy,<sup>22</sup> while others concluded that the more efficacious medication initially is more cost effective.<sup>23</sup> In the United States, terbinafine was approved for over-thecounter sale in 1999. Since then, the cost of terbinafine to consumers has declined significantly, to the point where it is now comparable to over-the-counter imidazoles (see **Table 3**). Allylamines have demonstrated some degree of intrinsic anti-inflammatory activity.<sup>24</sup>

**Butenafine.** Butenafine is a topical benzylamine antifungal structurally related to the allylamines. Butenafine is fungicidal and has efficacy similar to the allylamines. In a 1-week trial of therapy for tinea pedis with twice-daily butenafine, mycological cure rates in excess of 75% were observed (LOE=1b).<sup>25</sup> In a trial of short-term therapy of tinea corporis, butenafine applied once-daily for 14 days led to high cure rates, symptom improvement, and increasing effectiveness 4 weeks after therapy was

Agent	Formulation	Frequency*	Duration*	NNT <sup>†</sup>	Cost <sup>‡</sup>
IMIDAZOLES	•				
Clotrimazole	1% cream 1% solution 1% swabs	Twice daily	2-4 weeks	2.9	\$ 7.99 (15 g) \$ 6.99 (10 mL) \$ 6.99 (36 ea.)
Econazole	1% cream	Twice daily	2-4 weeks	2.6	\$16.85 (15 g)
Ketoconazole	2% cream	Once daily	2-4 weeks	No data available	\$25.39 (15 g)
Miconazole	2% cream 2% spray 2% powder	Twice daily	2–4 weeks	2.8 (at 8 weeks)	\$ 6.99 (15 g) \$ 5.99 (3.5 oz) \$ 5.99 (3.5 oz)
Oxiconazole	1% cream 1% lotion	Once to twice daily	2-4 weeks	2.9	\$20.27 (15 g) \$34.19 (30 mL
Sulconazole	1% cream 1% solution	Once to twice daily	2-4 weeks	2.5	\$13.75 (15 g) \$26.57 (30 mL
ALLYLAMINE	S				
Naftifine	1% cream 1% gel	Once to twice daily	1–4 weeks	1.9	\$27.69 (15 g) \$51.39 (40 g)
Terbinafine	1% cream 1% solution	Once to twice daily	1–4 weeks	1.6 (1.7 for tinea cruris/tinea corporis at 8 weeks) <sup>18</sup>	\$ 8.99 (12 g) \$ 9.99 (30 mL)
BENZYLAMI	NE				
Butenafine	1% cream	Once to twice daily	1–4 weeks	1.9 (1.4 for tinea corporis and 1.5 for tinea cruris) <sup>26,27</sup>	\$ 9.99 (12 g)
OTHER					
Ciclopirox	0.77% cream 0.77% lotion	Twice daily	2–4 weeks	2.1	\$21.89 (15 g) \$37.99 (30 mL
Tolnaftate	1% powder 1% spray 1% swabs	Twice daily	4 weeks	3.6 (at 8 weeks)	\$ 3.99 (4 oz) \$ 5.49 (4 oz) \$ 6.99 (36 ea.)

†NNT, number needed to treat. NNT is calculated from systematic review of all randomized controlled trials for tinea pedia at 6 weeks after the initiation of treatment<sup>33</sup> except where otherwise noted. (See "Number needed to treat," page 866.)

‡Lowest cost available (including generic agents) based upon internet listings of national on-line pharmacies: www.drugstore.com, www.eckerd.com, and www.walgreens.com as of May 2003.

concluded (LOE=1b).<sup>26</sup> In treatment of tinea cruris, butenafine was highly effective in achieving mycologic cure after 2 weeks of once-daily treatment (LOE=1b).<sup>27</sup>

Few trials directly compare butenafine and other topical agents, but in stand-alone or placebo-controlled trials, butenafine has demonstrated efficacy similar to the allylamines terbinafine and naftifine. Butenafine was approved for over-the-counter sale in the United States in 2000.

**Ciclopirox.** Ciclopirox is a substituted pyridone unrelated to the imidazole or allylamine agents. In double-blind, placebo-controlled trials, ciclopirox demonstrated significant efficacy in treating dermatophyte infections (LOE=1b).<sup>28</sup> In head-to-head trials with the imidazole agent clotrimazole, ciclopirox demonstrated equivalent or slightly greater efficacy (LOE=1b).<sup>29,30</sup>

Ciclopirox applied twice daily is usually effective within 4 weeks of treatment. Ciclopirox is available only by prescription in the United States and is more expensive than most other topical antifungal agents. Ciclopirox has demonstrated intrinsic antiinflammatory activity equivalent to the allylamines (LOE=1b).<sup>31</sup> Due to the availability of agents with comparable or superior efficacy at much lower costs, ciclopirox should not be considered a first- or second-line agent in treating epidermal tinea infections.

**Tolnaftate.** Tolnaftate is an over-the-counter antifungal agent that has been available in the US since 1965. Tolnaftate is inexpensive and has often been used in powder formulation as prophylaxis against tinea, especially tinea pedis.

In systematic reviews of available placebocontrolled trials, 1% tolnaftate was shown to be less effective against tinea pedis than the azoles and allylamines, with a number needed to treat of 3.6 for tinea pedis (LOE=1a).<sup>13</sup> A comparative study has shown tolnaftate to be inferior to clotrimazole in the treatment of tinea pedis.<sup>32</sup> With its demonstrated inferiority to the azoles and allylamines, tolnaftate should not be considered a first- or second-line treatment for tinea infections.

## Oral antifungal agents

Oral antifungal agents are used for dermatophyte infections that are widespread, chronic, or markedly inflammatory, or that affect hyperkeratotic areas as in palmar or plantar tinea. They are also use for those with immunosuppression,<sup>16</sup> and for those in whom treatment with topical drugs has been unsatisfactory. Agents include griseofulvin, the azoles (ketoconazole, itraconazole, and fluconazole), and the allylamine terbinafine. **Table 4** summarizes pertinent comparative data regarding these agents.

**Griseofulvin.** Griseofulvin is the oldest of the systemic antifungal agents used for tinea infections, available for more than 40 years. Griseofulvin acts on susceptible fungal cells by inhibiting microtubule function. Griseofulvin is taken by adults once daily at 500 mg, for 4 to 6 weeks, and has demonstrated efficacy in the treatment of tinea infections.<sup>33</sup>

In a systematic review of comparative trials, oral griseofulvin was found to be significantly inferior to oral terbinafine in the treatment of tinea pedis (LOE=1a).<sup>33</sup> Likewise, terbinafine was found to be superior to griseofulvin in the treatment of tinea corporis and tinea cruris (LOE=1b).<sup>34</sup> In comparisons with ketoconazole, griseofulvin was equivalent in the treatment of dermatophytosis (LOE=2a).<sup>35</sup>

Griseofulvin has also been compared with itraconazole in various treatment schedules for tinea corporis, tinea cruris, tinea pedis, and tinea manus; it was found to be inferior in all treatment durations to a maximum of 3 months (LOE=1b).<sup>36</sup> In head-to-head comparisons between griseofulvin and fluconazole in the treatment of tinea corporis and tinea cruris, outcomes were not statistically significantly different, although a trend toward better clinical cures in the fluconazole arm was identified (LOE=1b).<sup>37</sup>

## TABLE 4

## Oral antifungal medications in the treatment of dermatomycosis

Comparison (with treatment costs)*		Outcomes	NNT or reduction in risk of failure to cure	Comments
ITRACONAZOLE (\$112-\$223.99) vs placebo	<b>A</b> <sup>40, 41</sup>	Itraconazole with much greater efficacy than placebo	NNT = 1.7 at 8 weeks after 1 week of treatment for tinea pedis; 1.8 at 4 weeks after 2 weeks of treatment for tinea corporis and tinea cruris	In multiple, well-designed RCT for tinea pedis, tinea corporis and tinea cruris
TERBINAFINE (\$112.99–\$329.9) vs placebo	<b>A</b> <sup>33, 44, 45</sup>	Terbinafine with much greater efficacy than with placebo	NNT = 1.5 at 8 weeks after 2 weeks of treatment for tinea pedis	Systematic review of RCT for tinea pedis and multiple, non-comparative trials for tinea corporis and tinea cruris
ITRACONAZOLE (\$112–\$223.99) vs Griseofulvin (\$50.99–\$71.40)	<b>A</b> <sup>36</sup>	Itraconazole with greater efficacy than Griseofulvin	Risk difference = 19% in treat- ment of tinea cruris/corporis and 37% in treatment of tinea pedis/manus	Systematic review of RCT for tinea corporis, tinea cruris, tinea manuus, and tinea pedis
TERBINAFINE (\$112.99–\$223.99)vs Griseofulvin (\$50.99–\$71.40)	<b>A</b> <sup>33</sup>	Terbinafine with greater efficacy than Griseofulvin	Risk difference = 50% at 8 weeks post-treatment	Systematic review of RCT for tinea pedis
KETOCONAZOLE (\$30.99–\$61.99) vs Griseofulvin (\$50.99–71.40)	<b>A</b> <sup>33</sup>	Approximately equal efficacy between Ketoconazole and Griseofulvin	Risk difference = No consistent difference favoring either agent	Systematic review of RCT for tinea pedis
FLUCONAZOLE (\$13.99–\$50.96) vs Griseofulvin (\$50.99–\$71.40)	<b>A</b> <sup>37</sup>	Non-significant trend toward greater effica- cy with Fluconazole	Risk difference = 12%	RCT for tinea corporis and tinea cruris
FLUCONAZOLE (\$13.99–\$50.96) vs Ketoconazole (\$30.99–\$61.99)	<b>B</b> <sup>39</sup>	Approximately equal efficacy between Fluconazole and Ketoconazole	Risk difference = 4% favoring fluconazole at 7 weeks post-treatment	Small RCT for all dermatomycosis
ITRACONAZOLE (\$112–\$223.99) vs Fluconazole (\$13.99–\$50.96)	<b>B</b> <sup>38</sup>	Approximately equal efficacy between Fluconazole and Itraconazole	Risk difference = 5% favoring itraconazole at 10 weeks post-treatment	Small RCT for tinea manuum and tinea pedis
TERBINAFINE (\$112.99–223.99) vs Itraconazole (\$112–\$223.99)	<b>A</b> <sup>33</sup>	Approximately equal efficacy between Terbinafine and Itraconazole	Risk difference = No consistent difference favoring either agent	Systematic review of RCT for tinea pedis

SOR: A = Multiple RCT or a systematic review of RCT; B = Trials of moderate strength, as in open

trials, noncomparative trials, or RCT with small size or poor follow-up. (See page 865 for full explanation of SOR ratings.)

\* Lowest cost available (including for generic agents) based upon internet listings of national on-line pharmacies, Drugstore.com, Eckerd.com, and Walgreens.com as of May 2003.

## Eradiction of fungal nail infections may help in controlling tinea pedis and tinea manuum

**Azoles.** Studies have made limited comparisons among the azoles (ketoconazole, itraconazole, and fluconazole) in the treatment of dermatophytosis. Small comparisons with limited power between itraconazole and fluconazole<sup>38</sup> and between ketoconazole and fluconazole<sup>39</sup> have demonstrated similar cure rates of about 90% for all 3 agents (LOE=**1b**). In a placebo-controlled comparison for treatment of tinea cruris and tinea corporis, 100 mg/d of itraconazole for 14 days was highly curative (LOE=**1b**).<sup>40</sup> In placebo-controlled trials of the treatment of tinea pedis, itraconazole was found to provide statistically significant cure rates in as little as 1 week (LOE=**1b**).<sup>41</sup>

Systematic review of trials between itraconazole (100 mg/d for 4 weeks) and terbinafine (250 mg/d for 2 weeks) for tinea pedis showed a non-statistically significant trend toward higher cure rate in those treated with terbinafine (LOE=1a).<sup>33</sup>

There are limited placebo-controlled trials evaluating fluconazole in the treatment of superficial fungal infections of the skin. In an open, noncomparative trial employing onceweekly dosing of fluconazole 150 mg for 1 to 4 weeks for tinea corporis and tinea cruris, clinical cure rate was 92% with long-term clinical cure rate of 88% (LOE=2b).42 Another study randomized 240 adults with skin dermatophytosis or cutaneous candidiasis to either fluconazole 150 mg/wk or fluconazole 50 mg/d for a maximum of 4 weeks (non-tinea pedis) to 6 weeks (tinea pedis) with positive clinical response of greater than 90% in both arms of treatment (LOE=2b).<sup>43</sup> Fluconazole has not been evaluated in direct comparison with terbinafine in the treatment of dermatophytic skin infections. Comparisons between azoles and griseofulvin have been discussed above.

**Terbinafine.** Oral terbinafine is effective in the treatment of skin dermatophytes. In a double-blind, placebo-controlled study of terbinafine 125 mg taken twice daily for 6 weeks, 65% of patients had mycologic cure at 2 weeks post-treatment (LOE=1b).<sup>44</sup> In an open, noncontrolled study of terbinafine 125 mg daily for one week, 100% mycologic cure was achieved in the treatment of tinea corporis and tinea cruris (LOE=2b).<sup>45</sup>

As noted above, terbinafine has shown efficacy superior to griseofulvin and itraconazole. No well-designed, comparative study was identified that showed any oral antifungal agent to be superior to terbinafine in the treatment of dermatophytic skin infections.

#### Summary of treatment recommendations

Based upon review of the available literature, it is recommended that clinicians consider the affordable and highly effective topical agents terbinafine and butenafine as first-line therapy for patients with uncomplicated epidermal tinea infections. While also highly effective, naftifine should be considered a second-line treatment due to its prescription-only availability and increased cost. The topical azoles clotrimazole and miconazole are marginally less effective than the allylamines, but are widely available and inexpensive. The prescription drug ciclopirox is slightly superior to the azoles, but its expense and availability make it a less desirable choice for most patients. Tolnaftate is cheap and widely available, but its relative inferiority to other topical agents limits its use in treatment of tinea infections. Tolnaftate may have some utility as a prophylactic against epidermal tinea infections in susceptible individuals.46

For patients with complicated epidermal tinea infections as described above, or for those with confirmed infection and treatment failure using topical agents, oral antifungal medications should be used. Terbinafine and itraconazole are both highly effective and safe in treating tinea infections. Despite their relatively high cost, either of these agents may be considered first-line therapies. Fluconazole has been evaluated in limited trials, but data at this time are insufficient to recommend that it be considered a first-line agent in treatment of epidermal tinea infection.

Griseofulvin may be considered a second-line agent as it has been shown to be clearly less efficacious than either terbinafine or itraconazole. Oral ketoconazole has a limited role in the treatment of tinea infections. It has demonstrated efficacy equivalent to or slightly superior to griseofulvin, but its association with potentially severe liver injury makes it a very problematic choice.

#### ADVERSE REACTIONS

As with any systemic medication, adverse effects may occur with oral antifungal agents. Oral antifungal agents are generally considered safe in the treatment of skin dermatophytoses. In systemic review of trials of oral antifungal agents in the treatment of tinea pedis, the most commonly identified adverse events were gastrointestinal complaints such as diarrhea or nausea, headaches, and skin complaints.<sup>33</sup>

Of particular note, ketoconazole has been repeatedly related to potentially serious hepatotoxicity, especially when used in longer duration of treatment.<sup>47</sup> One large cohort study found the incident rate of acute liver injury to be 134.1 per 100,000 person-months among ketoconazole users, compared with 10.4 and 2.5 for itraconazole and terbinafine, respectively.<sup>48</sup> Accordingly, baseline and monthly laboratory studies are advised when using ketoconazole.<sup>49</sup>

Serious complications associated with the use of topical antifungal agents are rare. As with any topical medication, local irritation and dermatitis may occur.

#### REFERENCES

 Smith ES, Fleischer AB, Friedman SR, Willford PM. Characteristics of office-based physician visits for cutaneous fungal infection: an analysis of 1990 to 1994 National Ambulatory Medical Care Survey Data. Cutis 2002; 69:191–202.

- Weitzman I, Chin NX, Kunjukunju N, Della-Latta P. A survey of dermatophytes isolated from human patients in the United States from 1993 to 1995. J Am Acad Dermatol 1998; 39:255-261.
- 3. Roscoe J, Farmer ER. Diseases caused by fungi. In: Farmer ER, Hood AF, eds. *Pathology of the Skin.* 2nd ed. New York: McGraw-Hill; 2000:611–633.
- Odom RB, James WD, Berger TG. Diseases resulting from fungi and yeasts. In: *Diseases of the Skin: Clinical Dermatology.* 9th ed. Philadelphia: WB Saunders; 2000:358–415.
- Habif TP. Superficial fungal infections. In: *Clinical Dermatology.* 3rd ed. St. Louis, Mo: Mosby; 1996: 362–408.
- Lousbergh D, Buntinx F, Pierard G. Diagnosing dermatomycosis in general practice. Fam Pract 1999; 16:611-615.
- 7. Kearse HJ, Miller OF. Tinea pedis in prepubertal children: does it occur? J Am Acad Dermatol 1988; 19:619–22.
- Kates SG, Nordstrom KM, McGinley KJ, Leyden JJ. Microbial ecology of interdigital infections of toe web spaces. J Am Acad Dermatol 1990; 22:578–582.
- 9. Lookingbill DP, Marks JG. Scaling papules, plaques, and patches. In: *Principles of Dermatology.* 2nd ed. Philadelphia: WB Saunders; 1993:136–159.
- Rosen T. Dermatophytosis: diagnostic pointers and therapeutic pitfalls. *Consultant* 1997; 37:1545–1557.
- 11. Sinski JT, Swanson JR, Kelley LM. Dermatophyte test medium: clinical and quantitative appraisal. J Inves Dermatol 1972; 58:405-411.
- Saag MS, Dismukes WE. Azole antifungal agents: emphasis on new triazoles. Antimicrob Agents Chemother 1988; 32:1–8.
- Crawford F, Hart R, Bell-Syer S, Torgerson D, Young P, Russell I. Topical treatments for fungal infections of the skin and nails of the foot (Cochrane Review). In: *The Cochrane Library*, Issue 1, 2003. Oxford: Update Software.
- Polak A. Antifungal activity of four antifungal drugs in the cutaneous retention time test. *Sabouraudia* 1984; 22:501–503.
- Gupta AK, Einarson TR, Summerbell RC, Shear NH. An overview of topical antifungal therapy in dermatomycosis. A North American perspective. *Drugs* 1998; 55:645–674.
- Drake LA, Dinehart SM, Farmer ER, et al. Guidelines of care for superficial mycotic infections of the skin: tinea corporis, tinea cruris, tinea faciei, tinea manuum, and tinea pedis. Guidelines/Outcomes Committee. American Academy of Dermatology. J Am Acad Dermatol 1996; 34:282-286.
- Jordon RE, Rapini RP, Rex IH Jr, et al. Once-daily naftifine cream 1% in the treatment of tinea cruris and tinea corporis. *Int J Dermatol* 1990; 29:441–442.
- Budimulja U, Bramono K, Urip S, et al. Once daily treatment with terbinafine 1% cream (Lamisil) for one week is effective in the treatment of tinea corporis and tinea cruris. A placebo-controlled study. *Mycoses* 2001; 44:300-306.
- Schuster I, Schaude M, Schatz F, et al. Preclinical characteristics of allylamines. In: Berg D, Plempel M, eds. *Sterol Biosynthesis Inhibitors*. Chichester, England: Ellis Horwood; 1988:449–470.
- 20. Evans EG, Seaman RA, James IG. Short-duration therapy with terbinafine 1% cream in dermatophyte skin infec-

tions. Br J Dermatol 1994; 130:83-87.

- Bonifaz A, Saul A. Comparative study between terbinafine 1% emulsion-gel versus ketoconazole 2% cream in tinea cruris and tinea corporis. *Eur J Dermatol* 2000; 10:107–109.
- Chren MM, Landefeld CS. A cost analysis of topical drug regimens for dermatophyte infections. JAMA 1994; 272:1922–1925.
- Davis R, Balfour JA. Terbinafine. A pharmacoeconomic evaluation of its use in superficial fungal infections. *Pharmacoeconomics* 1995; 8:253–269.
- Rosen T, Schell BJ, Orengo I. Anti-inflammatory activity of antifungal preparations. *Int J Dermatol* 1997; 36:788–792.
- 25. Savin R, De Villez RL, Elewski B, et al. One-week therapy with twice-daily Butenafine 1% cream versus vehicle in the treatment of tinea pedis: a multicenter, double-blind trial. J Amer Acad Dermatol 1997; 36:S15–S19.
- 26. Greer DL, Weiss J, Rodriguez DA, Hebert AA, Swinehart JM. A randomized trial to assess once-daily topical treatment of tinea corporis with butenafine, a new antifungal agent. J Amer Acad Dermatol 1997; 37:231–235.
- Lesher JL, Babel DE, Stewart DM, et al. Butenafine 1% cream in the treatment of tinea cruris: a multicenter, vehicle-controlled, double-blind trial. *J Amer Acad Dermatol* 1997; 36:S20–S24.
- Sehgal VN. Ciclopirox: a new topical pyrodonium antimycotic agent. A double-blind study in superficial dermatomycoses. Br J Dermatol 1976; 95:83–88.
- Bogaert H, Cordero C, Ollague W, Savin RC, Shalita AR, Zaias N. Multicentre double-blind clinical trials of ciclopirox olamine cream 1% in the treatment of tinea corporis and tinea cruris. J Int Med Res 1986; 14:210-216.
- Beyer M. Selected double-blind comparative studies on the efficacy and tolerance of ciclopiroxolamine solution and cream [in German]. Arzneimittelforschung 1981; 31:1378-1381.
- Rosen T, Schell BJ, Orengo I. Anti-inflammatory activity of antifungal preparations. Int J Dermatol 1997; 36:788–792.
- Woscoff A, Carageli S. Treatment of tinea pedis with sulconazole nitrate 1% cream or miconazole nitrate 2% cream. Curr Ther Res 1986; 39:753-757.
- 33. Bell-Syer SEM, Hart R, Crawford F, Torgerson DJ, Tyrell W, Russell I. Oral treatments for fungal infections of the skin of the foot (Cochrane Review). In: *The Cochrane Library, Issue* 1, 2003. Oxford: Update Software.
- Voravutinon V. Oral treatment of tinea corporis and tinea cruris with terbinafine and griseofulvin: a randomized double-blind comparative study. J Med Assoc Thai 1993; 76:388–393.
- Hay RJ, Clayton YM, Griffiths WA, Dowd PM. A comparative double-blind study of ketoconazole and griseofulvin in dermatophytosis. *Br J Dermatol* 1985; 112:691–696.
- 36. Lachapelle JM, De Doncker P, Tennstedt D, Cauwenbergh G, Janssen PA. Itraconazole compared with griseo-fulvin in the treatment of tinea corporis/cruris and tinea pedis/mannus: An interpretation of the clinical results of all completed double-blind studies with respect to the pharmacokinetic profile. *Dermatology* 1992; 184:45–50.
- 37. Faergemann J, Mork NJ, Haglund A, Odegard T. A multicentre (double-blind) comparative study to assess the safety and efficacy of fluconazole and griseofulvin in the treatment of tinea corporis and tinea cruris. *Br*

J Dermatol 1997; 136:575-577.

- Difonzo EM, Papini M, Cilli P, et al. A double blind study comparison of itraconazole and fluconazole in tinea pedis and tinea manuum. J Eur Acad Dermatol Venereol 1995; 4:148–152.
- Fischbein A, Haneke E, Lacner K. Comparative evaluation of oral fluconazole and oral ketoconazole in the treatment of fungal infections of the skin. *Intl J Dermatol* 1992; 31:12–16.
- Pariser DM, Pariser RJ, Ruoff G, Ray TL. Double-blind comparison of itraconazole and placebo in the treatment of tinea corporis and tinea cruris. J Amer Acad Dermatol 1994; 31:232-234.
- Svejgaard E, Avnstorp C, Wanscher B, Nilsson J, Heremans A. Efficacy and safety of short-term itraconazole in tinea pedis: a double-blind, randomized, placebocontrolled trial. *Dermatology* 1998; 197:368–372.
- 42. Suchil P, Gei FM, Robles M, Perera-Ramirez A, Welsh O, Male O. Once-weekly oral doses of fluconazole 150 mg in the treatment of tinea corporis/cruris and cutaneous candidiasis. *Clin Exp Dermatol* 1992; 17:397–401.
- 43. Nozickova M, Koudelkova V, Kulikova Z, Malina L, Urbanowski S, Silny W. A comparison of the efficacy of oral fluconazole, 150 mg/week versus 50 mg/day, in the treatment of tinea corporis, tinea cruris, tinea pedis, and cutaneous candidiasis. *Intl J Dermatol* 1998; 37:703–705.
- 44. Savin RC, Zaias N. Treatment of chronic moccasin-type tinea pedis with terbinafine: a double-blind, placebocontrolled trial. J Am Acad Dermatol 1990; 23:804–807.
- Farag A, Taha M, Halim S. One-week therapy with oral terbinafine in cases of tinea cruris/corporis. *Br J Dermatol* 1994; 131:684–686.
- Smith EB, Dickson JE, Knox JM. Tolnaftate powder in prophylaxis of tinea pedis. South Med J 1974; 67:776–778.
- Lewis JH, Zimmerman HJ, Benson GD, Ishak KG. Hepatic injury associated with ketoconazole therapy: analysis of 33 cases. *Gastroenterology* 1984; 86:503–513.
- 48. Garcia Rodriguez LA, Duque A, Castellsague J, Perea-Gutthann S, Stricker BH. A cohort study on the risk of acute liver injury among users of ketoconazole and other antifungal drugs. Br J Clin Pharmacol 1999; 48:847–852.
- Lake-Bakaar G, Scheuer PJ, Sherlock S. Hepatic reactions associated with ketoconazole in the United Kingdom. Br Med J (Clin Res Ed) 1987; 294:419–422.
- Haldane DJ, Robart E. A comparison of calcofluor white, potassium hydroxide, and culture for the laboratory diagnosis of superficial fungal infection. *Diagn Microbiol Infect Dis* 1990; 13:337–339.
- Miller MA, Hodgson Y. Sensitivity and specificity of potassium hydroxide smears of skin scrapings for the diagnosis of tinea pedis. *Arch Dermatol* 1993; 129:510–511.