DERMATOPATHOLOGY DIAGNOSIS

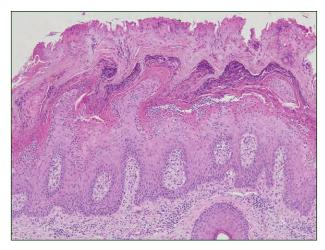

H&E, original magnification $\times 100$.

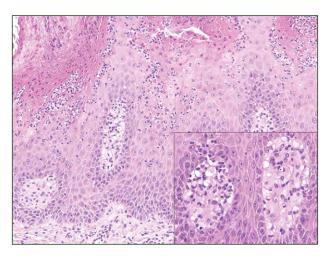

H&E, original magnification $\times 200$ (original magnification $\times 400$ [inset in bottom right corner]).

The best diagnosis is:

- a. epidermolytic acanthoma
- b. myrmecia
- c. verruca vulgaris
- d. verruciform xanthoma
- e. warty dyskeratoma

PLEASE TURN TO PAGE 285 FOR DERMATOPATHOLOGY DIAGNOSIS DISCUSSION

Maria R. Robinson, MD; Shane A. Meehan, MD

From the Ronald O. Perelman Department of Dermatology, New York University, New York. The authors report no conflict of interest.

Correspondence: Maria R. Robinson, MD, Ronald O. Perelman Department of Dermatology, New York University, 530 First Ave, Ste 7J, New York, NY 10016 (Maria.robinson@nyumc.org).

272 CUTIS® WWW.CUTIS.COM

Verruciform Xanthoma

asymptomatic, flat, solitary papules or plaques on the oral mucosa but also can occur on the genital mucosa and other cutaneous sites. On low-power magnification, they have a verruca vulgaris—like appearance due to characteristic acanthosis, papillomatosis, and hyperkeratosis (Figure 1). Additionally, there often are numerous neutrophils in the upper layers of the epidermis with overlying parakeratosis. Large foamy macrophages (xanthoma cells) fill the papillary dermis (Figure 2). Distinct characteristic features seen in verruca vulgaris include

the presence of koilocytes, coarse hypergranulosis, papillomatosis, and rete ridges that curve inward (Figure 3). Myrmecia are predisposed to involvement of palmoplantar skin and are associated with *Human papillomavirus 1*. Myrmecia characteristically have larger eosinophilic keratohyalin granules within the upper spinous layers and display a more endophytic growth pattern (Figure 4). Warty dyskeratomas also have an endophytic growth pattern, but they demonstrate acantholytic dyskeratosis with occasional overlying parakeratosis (Figure 5). Epidermolytic acanthomas are solitary lesions that may resemble verruca

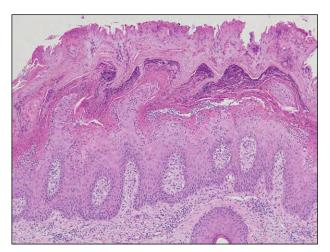

Figure 1. Acanthosis, papillomatosis, and hyperkeratosis (H&E, original magnification \times 100).

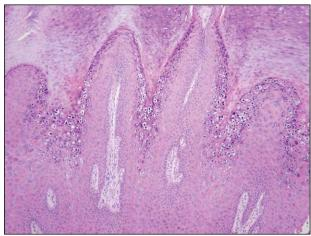

Figure 3. Papillomatosis with coarse hypergranulosis and koilocytes of verruca vulgaris (H&E, original magnification ×100).

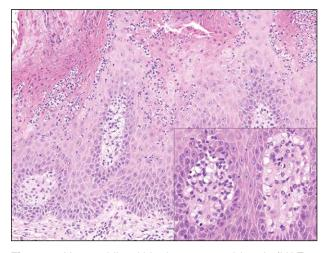

Figure 2. Neutrophils within the upper epidermis (H&E, original magnification ×200) and foamy macrophages fill the papillary dermis (H&E, original magnification ×400 [inset in bottom right corner]).

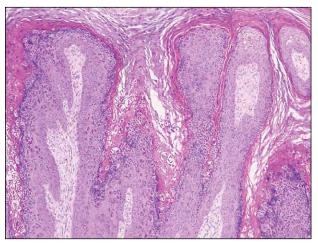

Figure 4. Papillomatosis and large eosinophilic keratohyalin granules of myrmecia (H&E, original magnification ×100).

WWW.CUTIS.COM VOLUME 91, JUNE 2013 285

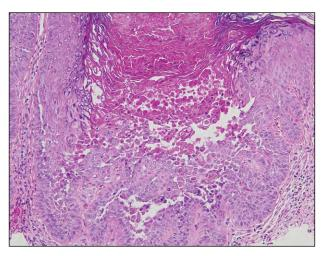

Figure 5. Acantholytic dyskeratosis of warty dyskeratoma (H&E, original magnification ×200).

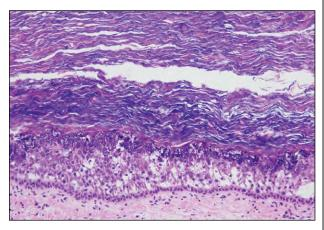

Figure 6. Hypergranulosis, hyperkeratosis, and epidermal vacuolar degeneration of epidermolytic acanthoma (H&E, original magnification ×200).

vulgaris on low power but have hypergranulosis, hyperkeratosis, and vacuolar degeneration of the upper epidermis (Figure 6).²

REFERENCES

- 1. Mohsin SK, Lee MW, Amin MB, et al. Cutaneous verruciform xanthoma: a report of five cases investigating the etiology and nature of xanthomatous cells. Am J Surg Pathol. 1998;22:479-487.
- 2. Weedon D. Weedon's Skin Pathology. 3rd ed. London, England: Elsevier; 2010.

286 CUTIS®