# Syphilis, Leprosy, and Human Immunodeficiency Virus Coinfection: A Challenging Diagnosis

Claudia Fernanda Dias Souza, MD; Eduardo Bornhausen-Demarch, MD; Aline Gesualdo Prata, MD; Felipe Cupertino de Andrade, MD; Mariana Paulsen Fernandes, MD; Marcia Regina Araújo Lopes, MD; José Augusto da Costa Nery, MD, PhD

#### **Practice Points**

- Observe the patient as a human being, regardless of his/her social class, race, or sexual preference.
- · As health care professionals, keep up-to-date through continuing medical education.
- Provide health education on sexually transmitted diseases and infectious diseases, giving patients an understanding of self-protection.

The association between syphilis, leprosy, and human immunodeficiency virus (HIV) is not well documented, and the emergence of isolated cases raises the interest and indicates that this triple coinfection can occur. We report the case of a 42-year-old man from Rio de Janeiro, Brazil, who presented with erythematous papules on the trunk, back, and upper and lower extremities; an erythematous plaque on the upper abdomen; and an erythematous violaceous plaque on the right thigh with altered sensitivity. Laboratory investigation showed a reagent VDRL test (1:512) and positive test results for Treponema pallidum hemagglutination. Treatment with benzathine penicillin (2,400,000 U intramuscularly) was started

The authors report no conflict of interest.

Correspondence: Claudia Fernanda Dias Souza, MD, Rua do Catete, 310/1106, Catete, Rio de Janeiro, Brazil 22220-001 (cfdsouza.rj@gmail.com).

(2 doses 1 week apart). On follow-up 40 days later, the lesions showed partial improvement with persistence of the plaques on the right thigh and upper abdomen as well as a new similar plaque on the back. Further laboratory examinations showed negative bacilloscopy, positive HIV test, and histologic findings consistent with tuberculoid leprosy. The patient was started on multidrug therapy for paucibacillary leprosy with clinical improvement; the patient also was monitored by the HIV/AIDS department. We emphasize the importance of clinical suspicion for a coinfection case despite the polymorphism of these diseases as well as the precise interpretation of laboratory and histopathology examinations to correctly manage atypical cases.

Cutis. 2013;92:71-76.

Syphilis, a chronic systemic infection caused by Treponema pallidum, usually is sexually transmitted and is characterized by periods of active disease or latency. The primary lesion typically arises after an incubation period of 2 to 6 weeks and usually is attributed to local lymphadenopathy. The secondary stage, caused by intense bacterial growth, is associated with the development of disseminated mucocutaneous lesions and generalized

VOLUME 92, AUGUST 2013 71

Drs. Souza, Bornhausen-Demarch, Prata, Fernandes, Lopes, and Nery are from the Instituto de Dermatologia Professor Rubem David Azulay–Santa Casa da Misericórdia Hospital of Rio de Janeiro, Brazil. Dr. Bornhausen-Demarch also is from the Federal Bonsucesso Hospital of Rio de Janeiro. Dr. Andrade is from the University Hospital and School of Medicine, Federal University of Rio de Janeiro. Dr. Nery also is from the Instituto Oswaldo Cruz (FIOCRUZ), Rio de Janeiro.

lymphadenopathy, followed by a latent period of a subclinical infection lasting many years. In approximately 33% of untreated cases, the tertiary stage starts after a long period with mucocutaneous and musculoskeletal lesions, aortitis, and/or symptomatic central nervous system disease.<sup>1</sup>

Leprosy, a chronic infectious disease caused by Mycobacterium leprae, was first described in ancient Indian texts of the sixth century BC.<sup>2</sup> Clinically, leprosy is characterized by signs and symptoms usually confined to the skin, resulting from the impairment of peripheral nerves and/or worsening of health in reactional cases. As the disease evolves, other organs may be affected. The characteristic M leprae tropism for peripheral nerves and certain immunologically mediated reactional states is the main cause of morbidity in leprosy. When left untreated, leprosy tends to cause typical disabilities that have resulted in a deep social stigma due to the person-to-person transmission of disease. With early diagnosis and adequate antibiotic therapy, patients now can have productive lives, and the visible manifestations or deformities caused by the disease are largely preventable.<sup>1</sup>

The interaction between human immunodeficiency virus (HIV) and leprosy is not fully understood. The incidence rate of leprosy is not higher in HIV patients. The clinical course of leprosy is not changed by coinfection with HIV. In fact, most reports show no clinical, immunological, or histological changes with HIV coinfection, and therefore there is no need for changes in leprosy management. However, HIV-positive patients are more likely to contract syphilis, making it more difficult to treat.<sup>3,4</sup>

The spread of HIV in the 1980s led to the resurgence of rare diseases, such as progressive multifocal leukoencephalopathy, *Rhodococcus* infection, and other CD4-dependent opportunistic diseases, and also influenced the natural course of other diseases such as syphilis, resulting in the modification of clinical forms, changes in laboratory tests, and cases of rapid progression to later stages. Thus diagnosis of syphilis in the HIV era became much more difficult.<sup>1,5</sup>

Syphilis and leprosy share common characteristics, such as cutaneous lesions with high polymorphism, that hinder the differential diagnosis and laboratory tests, which are not clear in certain situations and interfere with the confirmation of the clinical diagnosis. The most frequent signs of both diseases are cutaneous in nature and can manifest in virtually all forms of dermatologic lesions (eg, macules, papules, nodules, tubercles, plaques, infiltrations). These nonspecific lesions can arise in both diseases in various forms or stages either alone or in various combinations, making clinical diagnosis a challenge. Secondary syphilis usually manifests as localized or diffuse symmetric mucocutaneous lesions and painless generalized lymphadenopathy. Cutaneous lesions of tuberculoid leprosy, on the other hand, usually consist of brownish or reddish brown plaques that are clearly demarcated and hypesthetic, often with erythematous elevated edges. In the affected area, there usually is a lack of cutaneous components (eg, sweat glands, hair follicles); therefore, the lesion is dry, scaly, and anhidrotic.<sup>1,6</sup>

We report a case of syphilis, leprosy, and HIV coinfection, which is not well represented in the literature. These diseases, which are endemic in Brazil, may have clinical similarities, making the diagnosis a challenge.

### **Case Report**

A 42-year-old man from Rio de Janeiro, Brazil, presented for treatment of "red spots" on his skin that had developed 2 weeks prior; he also reported tingling in the hands and feet and a mild fever. Physical examination revealed erythematous papules on the trunk (Figure 1), back, and upper and lower extremities; an

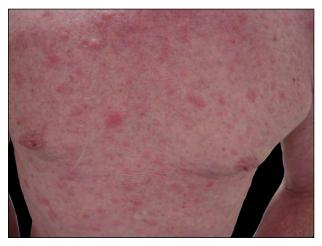

**Figure 1.** Widespread exanthema of red papules (papular syphilide).

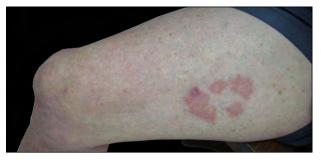

**Figure 2.** Early bounded plaque on the right thigh with marked alteration of thermal, tactile, and pain sensitivity.

erythematous plaque on the upper abdomen; and an erythematous violaceous plaque on the right thigh with altered sensitivity (Figure 2). Laboratory investigation showed a reagent VDRL test (1:512) and positive test results for T pallidum hemagglutination. Treatment with benzathine penicillin (2,400,000 U intramuscularly) was initiated, 2 doses 1 week apart. On follow-up 40 days later, the lesions showed partial improvement with persistence of the plaques on the right thigh and upper abdomen (Figure 3) as well as a new similar plaque on the back. Laboratory investigation included bacilloscopy, a complete blood cell count, liver and kidney function, and HIV serology. Bacilloscopy was negative and HIV serology was positive (2 enzyme-linked immunosorbent assay and Western blot test reagents). Other tests revealed no abnormalities. We also performed biopsies on plaques from both the thigh and abdomen, which showed findings consistent with tuberculoid leprosy (Figure 4). The patient was started on multidrug therapy for paucibacillary leprosy, as recommended by the World Health Organization,<sup>7</sup> with clinical improvement (Figures 5 and 6). Physiotherapy evaluation revealed disability grade 0. The patient also was monitored by the HIV/AIDS department.

### Comment

Although scarce, reports of clinical and pathologic findings in patients with active syphilis and HIV infection suggest that granulomatous infiltrates are common during the short stage of secondary syphilis in HIV-positive patients.<sup>5</sup> Other histopathologic details have been reported in a case of syphilis

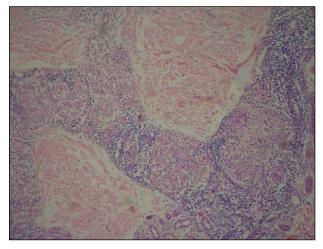

**Figure 4.** Histopathology showed periadnexal tuberculous granulomas (H&E, original magnification ×100).

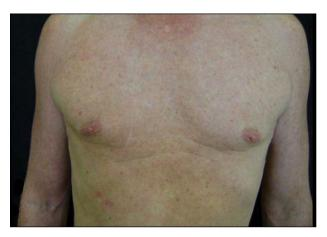

**Figure 5.** After 4 months of multidrug therapy for paucibacillary leprosy, lesions on the abdomen regressed.

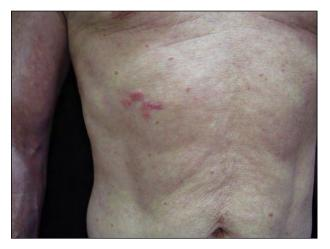

**Figure 3.** After the second dose of benzathine penicillin (total dose of 4,800,000 U intramuscularly), almost complete regression of skin lesions was achieved but with a persistent erythematous plaque on the abdomen.

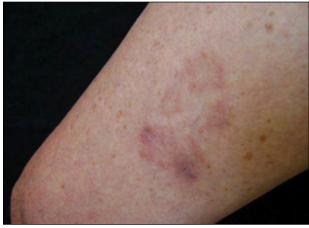

**Figure 6.** Postinflammatory hyperpigmentation on the right thigh after 4 months of multidrug therapy for paucibacillary leprosy.

WWW.CUTIS.COM

VOLUME 92, AUGUST 2013 73

suggesting leprosy.<sup>8</sup> Granulomatous lesions are characteristic of tertiary syphilis, but small granulomas with Langhans giant cells can be found in early lesions. The inflammatory infiltration of some nerve branches is one of the alterations that can be seen on cutaneous lesions of secondary syphilis.<sup>6</sup>

A study of 51 patients in a leprosy hospital identified no significant association between leprosy and HIV, but the spread of other sexually transmitted diseases was suggested because patients living apart in this community may constitute potential reservoirs of these diseases.<sup>9</sup>

One report in the literature described a triple coinfection of syphilis, leprosy, and HIV. It was reported in Paraguay as borderline leprosy.<sup>10</sup>

In another study, a biopsy of a plaque revealing a granulomatous infiltrate distributed around vessels, appendages, and nerve fibers, which was suggestive of tuberculoid leprosy, led the physicians to start therapy for leprosy.<sup>8</sup> Because the patient showed no improvement after 3 months of specific treatment, the physicians reviewed the histopathology and a hematoxylin and eosin stain revealed plasmocyte cell infiltration among the dermal vessels and between the granuloma cells, suggestive of syphilis, which had not been detected before. Further, a VDRL test was reactive.<sup>8</sup>

It has been speculated that HIV and M leprae coinfection may exacerbate the pathogenesis of leprosy lesions and/or lead to increased susceptibility to leprosy, as seen in tuberculosis; however, to our knowledge, this point has not been proven. In contrast, initiation of highly active antiretroviral therapy (HAART) has been reported to be associated with anecdotal activation of M leprae infection and exacerbation of existing leprosy lesions. To determine if HAART is associated with worsening of the manifestations of leprosy, a cohort of leprosy patients recruited between 1996 and 2006 at the Oswaldo Cruz Foundation (FIOCRUZ) Leprosy Outpatient Clinic in Rio de Janeiro was studied longitudinally. The conclusion was that HAART and immune reconstitution were critical factors driving the development and/or clinical appearance of leprosy lesions.<sup>11</sup>

Vinay et al<sup>12</sup> reported that the incidence of leprosy in patients on HAART treatment was 5.22 per 1000 person-years (95% confidence interval, 2.25-10.28). This high incidence suggests that there should be regular examination of HIV-infected individuals for clinical signs of leprosy.<sup>12</sup>

Some data suggest that immune-mediated reactions that complicate leprosy occur at a higher frequency in patients with coinfection. Reports exist of leprosy presenting as immune reconstitution disease among patients commencing HAART. We speculate that this paradox may relate to differences between the activation state and rates of cell turnover within leprosy and tuberculosis granulomas that differentially affect the susceptibility of the granulomas to HIV. The interactions between leprosy and HIV have not been well studied, and further research on the clinical, pathological, and management aspects of this coinfection are necessary.<sup>13</sup>

The potent effects of HIV infection on the human immune system, the complexity of the host-parasite interaction in leprosy, and the paucity of current information on the evolution of the classic clinical presentation of disease in coinfected patients make this area fertile ground for clinical and immunologic investigation. Sparse but tantalizing evidence suggests that infection with HIV may increase the incidence of leprosy among individuals with subclinical infection with *M leprae*, either by shortening the incubation period or increasing disease penetrance.<sup>14</sup>

The persistence of *T pallidum* infection through the years, along with the establishment of HIV, has been modifying the disease course of syphilis and causing different clinical manifestations. With an increasing incidence, latent stages and atypical courses of syphilis with HIV coinfection are expected.<sup>15</sup> Syphilis must always be recalled in atypical and polymorphic cutaneous presentations, and its association with HIV requires further investigation.<sup>16</sup> A study of 830 HIV/AIDS patients revealed a 2.7% prevalence of syphilis. Men who have sex with men were most affected.<sup>17</sup> Other studies of this association show that syphilis is the main sexually transmitted disease associated with HIV, especially among men who have sex with men.<sup>18</sup>

Studies suggest that syphilis, similar to many other acute infections, causes transient increases in the viral load and decreases in the CD4 lymphocyte count that resolve after the infection is treated.<sup>19-22</sup> It is possible that these transient increases in viral load contribute to the increased risk for HIV transmission among patients with concordant HIV infection and syphilis.<sup>23,24</sup> It is unknown how these transient changes affect the overall course of HIV or the risk for syphilis transmission. The striking increase in the prevalence of concordant HIV infection and syphilis observed by clinicians and public health officers over the last decade has renewed interest in the subject. Although the effect of HIV infection on the evolution of the classic clinical presentation of syphilis has long been understood, it was not until recently that the impact of syphilis on the course of HIV infection was documented. Despite an improved understanding of the interaction of these 2 conditions, many controversies still exist.<sup>25</sup> The treatment of our patient in relation to syphilis included 2 doses of benzathine

WWW.CUTIS.COM

Copyright Cutis 2013. No part of this publication may be reproduced, stored, or transmitted without the prior written permission of the Publisher.

penicillin based on clinical and neurologic examination as well as lumbar puncture, which showed no changes. Dissenting opinions of expert centers may exist in relation to such treatment due to HIV coinfection, but here we followed the protocol of the World Health Organization, keeping the standard treatment as in non-HIV patients and also in relation to leprosy. Both the frequency and the severity of neurologic involvement in secondary syphilis are greatly increased in patients with HIV. Somewhat surprisingly, there is little evidence to suggest that the dermatologic manifestations of secondary syphilis are more striking in HIV-infected patients or that there is an increase in syphilitic hepatitis, arthritis, or osteitis.<sup>26</sup>

Despite the availability of efficient drugs, early diagnosis and effective treatment strategies have not been enough to achieve the goal of eliminating leprosy and syphilis as public health concerns. The socioeconomic component contributes to maintaining leprosy as an endemic disease. Treatment strategies must consider social, cultural, and economic aspects to be successful. Identifying the origin of beliefs established and rooted into people's thoughts is important for understanding the problems related to treatment (eg, low adherence).

In the 1940s and 1950s, the prevalence of syphilis decreased following the introduction of penicillin; however, the incidence started to rise again in the 1960s and 1970s with the sexual liberty encouraged by the use of oral contraceptives and a change in people's habits and values. Thus changes in sexual behavior, such as reducing the number of partners, and the methodical use of contraceptives are needed. It also is essential to diagnose and treat infected patients early, offer counseling services that are sensitive to the sociocultural and anthropological aspects of the disease, and increase disease detection and intervention efforts.

## Conclusion

Few reports in the literature show coinfection of secondary syphilis, tuberculoid leprosy, and HIV infection. In our patient, the simultaneous presence of these diseases was demonstrated by the clinical history and laboratory investigation. We emphasize the importance of clinical suspicion for coinfection despite the polymorphism of these diseases as well as precise interpretation of laboratory and histopathology examinations to correctly manage atypical cases.

### REFERENCES

 Lukehart SA. Syphilis. In: Longo DL, Fauci AS, Kasper DL, et al, eds. *Harrison's Principles of Internal Medicine*. 18th ed. New York, NY: McGraw Hill; 2012:1380-1388.

- Robbins G, Tripathy VM, Misra VN, et al. Ancient skeletal evidence for leprosy in India (2000 B.C.). *PLoS One*. 2009;4:e5669.
- 3. Hussain T, Sinha S, Kulshreshtha KK, et al. Seroprevalence of HIV infection among leprosy patients in Agra, India: trends and perspective. *Int J Lepr Other Mycobact Dis.* 2005;73:93-99.
- Nelson KE. Leprosy and HIV infection (rarely the twain shall meet?). Int J Lepr Other Mycobact Dis. 2005;73:131-134.
- 5. Fonseca E, García-Silva J, del Pozo J, et al. Syphilis in an HIV infected patient misdiagnosed as leprosy. J Cutan Pathol. 1999;26:51-54.
- Romanini AM, Souza DS, Yuge S, et al. Sífilis secundária tardia granulomatosa exuberante como diagnóstico diferencial de hanseníase tuberculóide reacional. An Bras Dermatol. 2005;80(suppl 2):S170.
- 7. Leprosy Elimination Group. Guide to Eliminate Leprosy As a Public Health Problem. Geneva, Switzerland: World Health Organization; 2000.
- 8. Schettini APM, Sardinha JCG, Júnior RCS, et al. Syphilis mimicking borderline (BT) leprosy. historical, clinical and public health interfaces [in Portuguese]. *J Bras Doenças Sex Transm.* 2004;16:67-72.
- 9. Nwosu CM, Nwosu SN, Okoye KC. Human immunodeficiency virus and *Treponema pallidum* infections in Nigerian patients with leprosy. *Int J STD AIDS*. 1994;5:48-51.
- Graf von Ballestrem W, Alvarenga A, et al. Leprosy in HIV-positive and syphilitic young Paraguayan man. Acta Leprol. 1992;8:103-104.
- 11. Sarno EN, Illarramendi X, Nery JA, et al. HIV-M. *leprae* interaction: can HAART modify the course of leprosy? *Public Health Rep.* 2008;123:206-212.
- Vinay K, Smita J, Nikhil G, et al. Human immunodeficiency virus and leprosy coinfection in Pune, India [published online ahead of print July 22, 2009]. *J Clin Microbiol*. 2009;47:2998-2999.
- 13. Ustianowski AP, Lawn SD, Lockwood DN. Interactions between HIV infection and leprosy: a paradox. *Lancet Infect Dis.* 2006;6:350-360.
- 14. Miller RA. Leprosy and AIDS: a review of the literature and speculations on the impact of CD4+ lymphocyte depletion on immunity to Mycobacterium leprae. Int J Lepr Other Mycobact Dis. 1991;59:639-644.
- Spornraft-Ragaller P, Boashie U, Friedrich K, et al. Late secondary syphilis with ulceration of the tongue during HIV coinfection: case report [in German]. *Hautarzt*. 2006;57:1005-1008.
- 16. Azevedo AWS, Campos-do-Carmo G, Soares-Quinete S, et al. Severe syphilis in patient infected with HIV. *Med Cutan Iber Lat Am.* 2009;37:98-101.
- 17. Signorini DJ, Monteiro MC, de Sá CA, et al. Prevalence of HIV-syphilis coinfection in a university hospital in the city of Rio de Janeiro in 2005 [in Portuguese]. *Rev Soc Bras Med Trop.* 2007;40:282-285.

- Paz-Bailey G, Mayers A, Blank S, et al. A case-control study of syphilis among men who have sex with men in New York City: association with HIV infection. Sex Transm Dis. 2004;31:581-587.
- Baeten JM, Overbaugh J. Measuring the infectiousness of persons with HIV-1: opportunities for preventing sexual HIV-1 transmission. *Curr HIV Res.* 2003;1:69-86.
- Sadiq ST, McSorley J, Copas AJ, et al. The effects of early syphilis on CD4 counts and HIV-1 RNA viral loads in blood and semen. Sex Transm Infect. 2005;81:380-385.
- Kofoed K, Gerstoft J, Mathiesen LR, et al. Syphilis and human immunodeficiency virus (HIV)-1 coinfection: influence on CD4 T-cell count, HIV-1 viral load, and treatment response. Sex Transm Dis. 2006;33:143-148.
- 22. Dyer JR, Eron JJ, Hoffman IF, et al. Association of CD4 cell depletion and elevated blood and seminal plasma human immunodeficiency virus type 1 (HIV-1) RNA concentrations with genital ulcer disease in HIV-1-infected men in Malawi. J Infect Dis. 1998;177:224-227.
- Buchacz K, Patel P, Taylor M, et al. Syphilis increases HIV viral load and decreases CD4 cell counts in HIVinfected patients with new syphilis infections. *AIDS*. 2004;18:2075-2079.
- 24. Quinn TC, Wawer MJ, Sewankambo N, et al. Viral load and heterosexual transmission of human immunodeficiency virus type 1. Rakai Project Study Group. *N Engl J Med.* 2000;342:921-929.
- 25. Zetola NM, Klausner JD. Syphilis and HIV infection: an update [published online ahead of print March 14, 2007]. *Clin Infect Dis*. 2007;44:1222-1228.
- Baughn RE, Musher DM. Secondary syphilitic lesions. Clin Microbiol Rev. 2005;18:205-216.

WWW.CUTIS.COM