# Pigmented Basal Cell Carcinoma of the Nipple: A Case Report and Review of the Literature

Patrick J. Brown, MD; Jeffrey M. Milch, DO; Chad M. Hivnor, MD

#### **Practice Points**

- Basal cell carcinoma should be considered in the differential diagnosis for any patient presenting with a lesion on the nipple or areola.
- Basal cell carcinoma of the nipple or areola may have increased metastatic potential; therefore, discussing appropriate staging measures with the patient and emphasizing routine dermatologic surveillance are prudent.

Although basal cell carcinoma (BCC) of the nipple-areola complex (NAC) is rare, it is important for dermatologists to be aware of this potential malignancy, as it is thought to behave more aggressively than BCC arising in other anatomic locations and also can mimic a number of more serious conditions. A review of the literature failed to generate a consensus regarding staging or treatment of BCC of the NAC; current therapies range from simple excision of the lesion to mastectomy with sentinel lymph node biopsy. We report the case of a 23-year-old man who presented with a pigmented BCC of the nipple to highlight several important aspects of the diagnosis; we also review 49 cases of BCC of the NAC from the literature and give our recommendations for treatment approach.

Cutis. 2013;92:253-257.

The authors report no conflict of interest.

The views expressed in this article are those of the authors and do not reflect the official policy or position of the US Department of the Army, the US Department of Defense, or the US Government. Correspondence: Jeffrey M. Milch, DO, Department of Family

Medicine, Carl R. Darnall Army Medical Center, 3600 Darnall Loop, Fort Hood, TX 76544 (jeffrey.milch@amedd.army.mil). The nipple-areola complex (NAC) is an unusual location for basal cell carcinoma (BCC). In 1979, Rahbari and Mehregan<sup>1</sup> reviewed 2126 consecutive cases of BCC and reported only 2 involving the NAC. Compared to all other malignancies of the breast, BCC of the NAC is relatively rare, accounting for only 2 in 10,000 cases.<sup>2</sup>

A PubMed search of articles indexed for MEDLINE using the term basal cell carcinoma or BCC and nipple or areola or chest or breast was performed and pertinent results were cross-referenced to vield 42 reports describing 49 BCCs of the NAC in 48 patients (1 patient had bilateral tumors).<sup>1-42</sup> The paucity of reported cases and a general lack of detail in reported cases have prohibited a consensus in the literature regarding the natural history of these lesions and their management. Recommendations for more aggressive staging and treatment of BCC of the NAC have been made in studies citing metastatic rates ranging from 9.1% to 11.5%, but no controlled trials have been performed.<sup>35,43</sup> We report the case of a 23-year-old man who presented with a pigmented BCC of the nipple to highlight several important aspects of the diagnosis; we also review 49 cases of BCC of the NAC from the literature and give our recommendations for treatment approach.<sup>1-42</sup>

#### **Case Report**

A 23-year-old man presented with a pigmented lesion on the right nipple of uncertain duration. On

VOLUME 92, NOVEMBER 2013 253

Copyright Cutis 2013. No part of this publication may be reproduced, stored, or transmitted without the prior written permission of the Publisher.

Drs. Brown and Hivnor are from the Department of Dermatology, San Antonio Military Medical Center, Texas. Dr. Milch is from the Department of Family Medicine, Carl R. Darnall Army Medical Center, Fort Hood, Texas.

examination edema was noted on the inferior half of the right nipple and the normal architecture was distorted by a well-demarcated, pink, semicircular papule with a diameter of approximately 6 mm. Dermoscopy revealed multiple pin-point pigmented macules that appeared as streaks of uniform pigmentation on the nipple from the 2- to 10-o'clock positions (Figure). Excisional biopsy revealed features that were consistent with pigmented BCC. The biopsy site was subsequently reexcised with 0.2-cm margins. No residual BCC was found on exhaustion of the tissue block. Sentinel lymph node biopsy was not pursued. At 5-year follow-up, the patient was doing well with no evidence of recurrence.

## Comment

A review of the literature revealed that BCC of the NAC has a predilection for males (65% [32/49]) over females (33% [16/49]).<sup>1-42</sup> Although it has been hypothesized that direct sun exposure to the chest accounts for the greater incidence of BCC of the nipples in men,<sup>11,13,15,24,25,28,36</sup> our review only yielded 2 cases attributed to sun exposure.<sup>11,36</sup> A true association between classic BCC risk factors such as direct sun exposure or exposure to ionizing radiation,

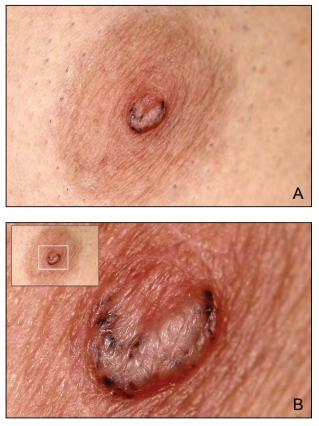

Pigmented basal cell carcinoma of the nipple (A and B).

arsenic, immunosuppressive medications, trauma, or burns, and formation of BCC on the NAC has never been established.<sup>27,29</sup> Alternatively, sporadic gene mutations and decreased immune surveillance secondary to UV light exposure at distant sites may play a role in the pathogenesis of BCC in locations that normally are sun protected, such as the nipples, axillae, and groin.<sup>29,44-46</sup>

The increase in malignant potential of BCC of the NAC remains largely anecdotal, as the true incidence of BCC of the NAC remains unknown and there likely is a bias toward reporting more interesting or advanced cases in the literature (ie, a publication bias favoring metastatic cases). Of the cases of BCC in the NAC that we reviewed, there were 2 cases of histologically confirmed axillary lymph node metastasis, thus suggesting a histologically confirmed metastatic rate of 4% (2/49).<sup>12,13</sup> In one case, lymph node metastasis was detected 4 years following nipple resection and adjuvant radiation therapy.<sup>13</sup> The second case report described a tumor that was "most likely" a BCC of the nipple based on immunohistochemical markers (ie, *a*-lactalbumin, mammary epithelial membrane antigen, and nonsquamous epithelial keratin intermediate filament negative; squamous epithelial keratin intermediate filament positive).<sup>12</sup> Two additional reports from 1927 and 1965 described clinically positive axillary lymph nodes but made no further comment regarding histologic evaluation.4,6 Another case found no histologic evidence of malignancy in clinically enlarged nodes from a patient with BCC of the NAC.<sup>34</sup> It is unknown if the greater reported incidence of metastasis from this anatomic region is a result of a reporting bias in the literature or truly represents the increased potential for malignancy secondary to rich angiolymphatic drainage,<sup>4,6,13,24,28,30</sup> invasion of lactiferous ducts by tumor cells,<sup>47</sup> or some other mechanism.

Although wide local excision is the most common surgical intervention for BCC of the NAC, concern of increased metastatic potential or positive biopsy margins led to simple mastectomy in 10 of the cases we reviewed<sup>2,6,12,13,16,18,31,34,35</sup> and sentinel lymph node biopsy without clinical lymphadenopathy in 3 cases.<sup>30,31,35</sup> More recently, Mohs micrographic surgery (MMS) has been utilized for its tissue-sparing benefits in this cosmetically concerning area.<sup>23,24,26,29,30</sup> Cosmesis has been preserved with a number of closure techniques following MMS to include island pedicle flaps and healing by secondary intention.<sup>36,37</sup>

Apart from the possible increase in metastatic potential, timely diagnosis of BCC of the NAC is of paramount importance, as these lesions can clinically mimic a host of serious conditions, including cutaneous extension of primary breast cancer (Table). Basal cell carcinoma of the NAC comprises only 0.02% of all breast malignancies.<sup>2</sup> In the cases we reviewed, morphologies ranged from eczematous patches to ulcerated fungating tumors. Although rare, primary melanoma of the NAC has been reported in the literature and can mimic pigmented BCC.<sup>48-51</sup> In a review of 14 cases, Papachristou et al<sup>48</sup> described 4 patients with axillary metastasis from primary NAC melanoma who died within 3 years of surgery. Pigmented BCC can be differentiated from melanoma by routine histologic examination alone, whereas differentiating melanoma from other entities in the differential diagnosis (eg, pigmented Paget disease, pigmented epidermotropic breast metastases) may require immunohistochemistry markers such as S-100, HMB-45 (human melanoma black),

# Differential Diagnosis of Basal Cell Carcinoma of the Nipple-Areola Complex

Benign neviª
Bowen disease
Contact dermatitis
Ductal papilloma
Eczema
Erosive adenomatosis
Leiomyoma
Malignant melanoma <sup>a</sup>
Paget disease
Papillomatosis
Pigmented epidermotropic metastases <sup>a</sup>
Pigmented Paget disease <sup>a</sup>
Primary breast cancer with epidermotropism
Seborrheic keratoses <sup>a</sup>
Squamous cell carcinoma
Syphilis
Syringomatous tumor
<sup>®</sup> Pigmented lesions.

MART-1 (melanoma-associated antigen recognized by T cells), microphthalmia transcription factor, cytokeratins, CEA (carcinoembryonic antigen), and EMA (epithelial membrane antigen).<sup>52</sup>

## Conclusion

To our knowledge, our patient represents the fifth case of pigmented BCC of the nipple reported in the literature.<sup>2,17,25</sup> In general, BCCs in this region represent a diagnostic dilemma because of their variable morphology and broad differential diagnosis. In the cases we reviewed, Paget disease was the leading diagnosis prior to histologic sampling. Although histologic examination is the gold standard for differentiating among cutaneous lesions in the NAC, a biopsy of every lesion is both impractical and unnecessary. Factors that may lower the threshold for biopsy include advanced age, persistent or unilateral lesions, ulceration, pigmentation, pathologic nipple discharge, and lesions commencing on the nipple that spread to the areola.<sup>10</sup> However, the predictive value of these clinical factors has not been prospectively studied in BCC because of its low incidence in this anatomic region.

Preliminary imaging is warranted if there is clinical or histological concern for underlying primary breast cancer. For localized BCC of the NAC without evidence of parenchymal changes, simple excision likely is adequate; however, MMS can improve cosmesis with its tissue-sparing effects. Although a publication bias almost certainly led to prior artificially inflated metastatic rates of 9.1% to 11.5%,<sup>35,43</sup> we cannot make any firm recommendations for or against sentinel lymph node biopsy based on these retrospective data and believe staging should be evaluated on a case-by-case basis. Although there has been little to no follow-up reported in most published cases, we know from Shertz and Balogh<sup>13</sup> that clinically evident lymph node metastasis can occur 4 years after initial excision with negative margins. For this reason, we agree with others who have encouraged the detailed reporting of BCCs of the NAC to better understand their natural history.<sup>27</sup> Genetic analysis for UV signature mutations in BCCs arising in unusual locations may help elucidate their pathologic basis.

#### REFERENCES

- 1. Rahbari H, Mehregan AH. Basal cell epitheliomas in usual and unusual sites. *J Cutan Pathol.* 1979;6:425-431.
- Congdon GH, Dockerty MB. Malignant lesions of the nipple exclusive of Paget's disease. Surg Gynecol Obstet. 1956;103:185-192.
- Robinson HB. Rodent ulcer of the male breast. Transact Pathol Soc London. 1893;44:147-148.

WWW.CUTIS.COM

VOLUME 92, NOVEMBER 2013 255

Copyright Cutis 2013. No part of this publication may be reproduced, stored, or transmitted without the prior written permission of the Publisher.

- Wainwright JM. Carcinoma of the male breast. Arch Surg. 1927;14:836-859.
- 5. Farrow JH. Benign and malignant lesions of the nipple. CA Cancer J Clin. 1958;8:16-19.
- 6. Wyatt AP. Basal cell carcinoma of the male breast. *Proc R* Soc Med. 1965;58:509-510.
- Davis AB, Patchefsky AS. Basal cell carcinoma of the nipple: case report and review of the literature. *Cancer*. 1977;40:1780-1781.
- 8. Lupton GP, Goette K. Basal cell carcinoma of the nipple. Arch Dermatol. 1978;114:1845.
- 9. Knudsen PJ. Basel cell carcinoma of the nipple [article in Danish]. Ugeskr Laeger. 1982;144:876-877.
- Sauven P, Roberts A. Basal cell carcinoma of the nipple. J R Soc Med. 1983;76:699-701.
- 11. Bruce S, Tschen JA, Goldberg LH. Basal-cell carcinoma of the nipple. *J Dermatol Surg Oncol.* 1985;11:424-425.
- Baker M, Kim HK, Todd M. Basal cell carcinoma masquerading as breast cancer in a male. *Breast.* 1985;11: 25-27.
- Shertz WT, Balogh K. Metastasizing basal cell carcinoma of the nipple. Arch Pathol Lab Med. 1986;110: 761-762.
- 14. Nirodi NS, Mudd DG. Basal cell carcinoma of the male nipple. *J R Coll Surg Edinb*. 1986;31:121-123.
- Cain RJ, Sau P, Benson PM. Basal cell carcinoma of the nipple. report of 2 cases. J Am Acad Dermatol. 1990;22 (2, pt 1):207-210.
- 16. Jones R, Wayte DM, Mitchell E, et al. Basal-cell carcinoma of the breast—treatment with retinoids. *Clin Exp Dermatol*. 1991;16:448-450.
- 17. Titzmann T, Peter RU, Thoma E, et al. Pigmented basalioma as pseudomelanoma of the breast [article in German]. *Hautarzt*. 1991;42:459-460.
- 18. Benharroch D, Geffen DB, Peiser J, et al. Basal cell carcinoma of the male nipple. case report and review of the literature. *J Dermatol Surg Oncol.* 1993;19:137-139.
- Song WW, Smith JG Jr, Thomas WO. Bilateral basal cell carcinoma of the breasts. J Am Acad Dermatol. 1993;28 (5, pt 1):777.
- Núñez M, Marqués A, de las Heras ME, et al. Bilateral basal cell carcinoma of the breasts in a woman. *J Dermatol*. 1995;22:226-228.
- Betti R, Bruscagin C, Inselvini E, et al. Basal cell carcinomas of covered and unusual sites of the body. *Int J Dermatol*. 1997;36:503-505.
- Cooper RA, Eilers DB. Mammographic findings in basal cell carcinoma of the male nipple. AJR Am J Roentgenol. 2000;175:1065-1066.
- 23. Sánchez-Carpintero I, Redondo P, Solano T. Basal cell carcinoma affecting the areola-nipple complex. *Plast Reconstr Surg.* 2000;105:1573.
- Zhu YI, Ratner D. Basal cell carcinoma of the nipple: a case report and review of the literature. *Dermatol Surg.* 2001;27:971-974.

- 25. Yamamoto H, Ito Y, Hayashi T, et al. A case of basal cell carcinoma of the nipple and areola with intraductal spread. *Breast Cancer.* 2001;8:229-233.
- Weber PJ, Moody BR, Foster JA. Series spiral advancement flap: an alternative to the ellipse. *Dermatol Surg.* 2001;27:64-66.
- 27. Betti R, Martino P, Moneghini L, et al. Basal cell carcinomas of the areola-nipple complex: case reports and review of the literature. *J Dermatol.* 2003;30:822-826.
- 28. Gupta C, Sheth D, Snower DP. Primary basal cell carcinoma of the nipple. *Arch Pathol Lab Med.* 2004;128:792-793.
- 29. Nouri K, Ballard CJ, Bouzari N, et al. Basal cell carcinoma of the areola in a man. J Drugs Dermatol. 2005;4: 352-354.
- Rosen N, Muhn CY, Bernstein SC. A common tumor, an uncommon location: basal cell carcinoma of the nipple and areola in a 49-year-old woman. *Dermatol Surg.* 2005;31:480-483.
- Huang CW, Pan CK, Shih TF, et al. Basal cell carcinoma of the nipple-areola complex: a case report. *Kaohsiung J Med Sci.* 2005;21:480-483.
- 32. Roland J, Schwartz A, Teal CB. Image of the month. basal cell carcinoma. *Arch Surg.* 2007;142:687.
- 33. Chu PY, Teng TH, Lee CC. Primary superficial basal cell carcinoma of the nipple. *Ann Saudi Med.* 2007;27:296-297.
- Kim JH, Oh JW, Shin DH, et al. Basal cell carcinoma of the nipple-areolar complex. J Korean Surg Soc. 2007;72:143-146.
- Avci O, Pabuççuoğlu U, Koçdor MA, et al. Basal cell carcinoma of the nipple—an unusual location in a male patient [published online ahead of print December 10, 2007]. J Dtsch Dermatol Ges. 2008;6:130-132.
- Sinha A, Langtry JA. Secondary intention healing following Mohs micrographic surgery for basal cell carcinoma of the nipple and areola. *Acta Derm Venereol.* 2011;91:78-79.
- Cummins DL, Yu Y, Finn DT. Island pedicle reconstruction of partial nipple and areola defect. *Dermatol Surg.* 2010;36:1459-1462.
- Takeno S, Kikuchi N, Miura T, et al. Basal cell carcinoma of the nipple in male patients with gastric cancer recurrence: report of a case [published online ahead of print August 11, 2010]. Breast Cancer. doi:10.1007/s12282-010-0217-6.
- Oram Y, Demirkesen C, Akkaya AD, et al. Basal cell carcinoma of the nipple: an uncommon but ever-increasing location [published online ahead of print January 12, 2012]. Case Rep Dermatol Med. 2011;2011:818291.
- Jung HJ, Jun JH, Kim HY, et al. Pigmented basal cell carcinoma of the nipple-areola complex in an elderly woman [published online ahead of print October 31, 2011]. Ann Dermatol. 2011;23(suppl 2):S201-S204.
- 41. Sharma A, Tambat RM, Singh A, et al. Basal cell carcinoma of the nipple areola complex. *J Midlife Health*. 2011;2:89-90.
- 42. Williams C, Hussain W. A low-risk tumour, at a high-risk site? basal cell carcinoma of the nipple-areola complex

Copyright Cutis 2013. No part of this publication may be reproduced, stored, or transmitted without the prior written permission of the Publisher.

[published online ahead of print January 18, 2013]. Br J Dermatol. 2013;168:901-903.

- Ferguson MS, Nouraei SA, Davies BJ, et al. Basal cell carcinoma of the nipple-areola complex [published online ahead of print July 29, 2009]. *Dermatol Surg.* 2009;35: 1771-1775.
- 44. Gibson GE, Ahmed I. Perianal and genital basal cell carcinoma: a clinicopatholgic review of 51 cases. J Am Acad Dermatol. 2001;45:68-71.
- 45. Gardner ES, Goldberg LH. Axillary basal cell carcinoma: literature survey and case report. *Dermatol Surg.* 2001;27:966-968.
- Strickland PT, Creasia D, Kripke ML. Enhancement of two-stage skin carcinogenesis by exposure of distant skin to UV radiation. J Natl Cancer Inst. 1985;74: 1129-1134.

- 47. Rosen PP. Rosen's Breast Pathology. 3rd ed. Philadelphia, PA: Lippincott, Williams, and Wilkins; 2008.
- 48. Papachristou DN, Kinne D, Ashikari R, et al. Melanoma of the nipple and areola. Br J Surg. 1979;66:287-288.
- 49. D'Aiuto G, Del Vecchio S, Mansi L, et al. Malignant melanoma of the nipple: a case studied with radiolabeled monoclonal antibody. *Tumori.* 1991;77:449-451.
- 50. Roses DF, Harris MN, Stern JS, et al. Cutaneous melanoma of the breast. *Ann Surg.* 1979;189:112-115.
- 51. Kinoshita S, Yoshimoto K, Kyoda S, et al. Malignant melanoma originating on the female nipple: a case report. *Breast Cancer.* 2007;14:105-108.
- Requena L, Sangueza M, Sangueza OP, et al. Pigmented mammary Paget disease and pigmented epidermotropic metastases from breast carcinoma. *Am J Dermatopathol.* 2002;24:189-198.