## Atrophic Erythematous Facial Plaques

## What's the diagnosis?

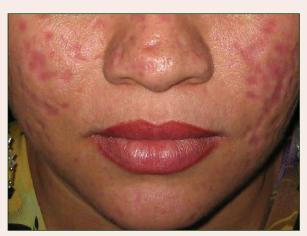

A 26-year-old woman presented with a 2-year history of facial lesions that had gradually increased in size and number. Initially they were tender and pruritic but eventually became asymptomatic. She denied aggravation with sun exposure and did not use regular sun protection. Multiple pulsed dye laser treatments to the lesions had not resulted in appreciable improvement. Review of systems revealed occasional blurred vision and joint pain in her wrist and fingers of her right hand.

Physical examination revealed a healthyappearing woman. On the forehead and bilateral

cheeks there were multiple atrophic, erythematous, sunken plaques with discrete borders. Each plaque measured more than 5 mm. Similar plaques were scattered across the frontal scalp, trunk, and upper extremities, though fewer in number and less atrophic with mild hyperpigmentation. There was diffuse hair thinning of the scalp. Laboratory test results included a normal complete metabolic panel, anti-nuclear antibody profile, and complete blood cell count.

Histopathology revealed a superficial and mid perivascular and perifollicular inflammatory infiltrate composed of lymphocytes, histiocytes, and melanophages. Vacuolar changes in the dermoepidermal junction were present. There were few dyskeratotic keratinocytes and mucin deposition present in the dermis. Direct immunofluorescence was not performed.

William S. Kaufman, MD; Elizabeth K. McNamara, MD; Rita Pichardo-Geisinger, MD

From Wake Forest University Baptist Medical Center, Winston-Salem, North Carolina.

The authors report no conflict of interest.

Correspondence: William S. Kaufman, MD, Wake Forest University Baptist Medical Center, Department of Dermatology, Medical Center Boulevard, Winston-Salem, NC 27157 (wkaufman@wakehealth.edu).

E4 CUTIS®

Copyright Cutis 2014. No part of this publication may be reproduced, stored, or transmitted without the prior written permission of the Publisher.

## The Diagnosis: Atrophic Lupus Erythematosus

utaneous lupus erythematosus is divided into acute, subacute, and chronic cutaneous lupus erythematosus (CCLE). There are more than 20 subtypes of CCLE mentioned in the literature including atrophic lupus erythematosus (ALE).<sup>1</sup> The most typical presentation is CCLE with discoid lesions. Most commonly, discoid CCLE is an entirely cutaneous process without systemic involvement. Discoid lesions appear as scaly red macules or papules primarily on the face and scalp.<sup>2</sup> They may evolve into hyperkeratotic plaques with irregular hyperpigmented borders and develop a central hypopigmented depression with atrophy and scarring.<sup>2,3</sup> Discoid CCLE has a female predominance and commonly occurs between 20 and 30 years of age. Triggers of discoid lesions include UV exposure, trauma, and infection.<sup>2</sup>

Our case of multiple atrophic plaques of the face, scalp, trunk, and upper extremities demonstrated a diagnostic challenge. Our patient presented with atrophic facial plaques, which are not typical of discoid lesions of CCLE. Our patient's findings appeared clinically similar to acne scarring or atrophoderma. Histology showed common features of CCLE, including basal liquefactive degeneration, thickening of the basement membrane zone, increased melanin, and a lymphocytic inflammatory infiltrate (Figure).<sup>2,3</sup> There was no evidence of hyperkeratosis, which often is seen in discoid lesions of CCLE.

Clinicopathologically, our case was consistent with ALE. A review of the literature revealed similar cases documented by Christianson and Mitchell<sup>4</sup> in 1969; they described annular atrophic plaques of the skin of unknown diagnostic classification. Chorzelski et al<sup>5</sup> reiterated the difficulty of defining diagnostically similar atrophic plaques of the face showing histopathologic features consistent with lupus and suggested these cases may represent an uncharacteristic presentation of discoid lupus erythematosus. Our patient demonstrated this rare subtype of discoid lupus erythematosus, known as ALE. There are few reports in the literature of ALE; thus we have managed our patient similar to other CCLE patients. Management of CCLE patients includes strict sun protection. Treatment options include corticosteroids, calcineurin inhibitors, antimalarial agents, and thalidomide.<sup>2</sup> Our patient started using tacrolimus ointment 0.1% daily and hydroxychloroquine 200 mg twice daily. She also was practicing strict photoprotection. The patient was lost to followup. Topical steroids are not an option in ALE. It is

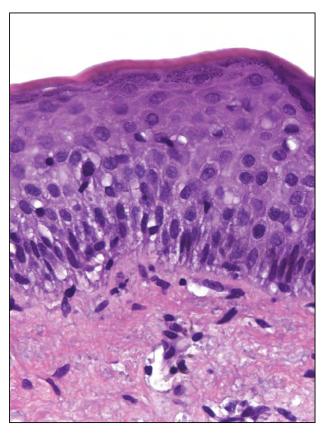

Vaculoar changes at the dermoepidermal junction with a perivascular and perifollicular inflammatory infiltrate of lymphocytes, histiocytes, and melanophages (H&E, original magnification  $\times$ 40).

important for dermatologists to recognize this rare variant of CCLE to prevent disfigurement.

## REFERENCES

- 1. Pramatarov KD. Chronic cutaneous lupus erythematosus clinical spectrum. *Clin Dermatol.* 2004;22:113-120.
- Rothfield N, Sontheimer RD, Bernstein M. Lupus erythematosus: systemic and cutaneous manifestations. *Clin Dermatol.* 2006;24:348-362.
- Al-Refu K, Goodfield M. Scar classification in cutaneous lupus erythematosus: morphological description [published online ahead of print July 14, 2009]. Br J Dermatol. 2009;161:1052-1058.
- Christianson HB, Mitchell WT. Annular atrophic plaques of the face. a clinical and histologic study. *Arch Dermatol.* 1969;100:703-716.
- Chorzelski TP, Jablonska S, Blaszyczyk M, et al. Annular atrophic plaques of the face. a variety of atrophic discoid lupus erythematosus? *Arch Dermatol.* 1976;112:1143-1145.