DERMATOPATHOLOGY DIAGNOSIS

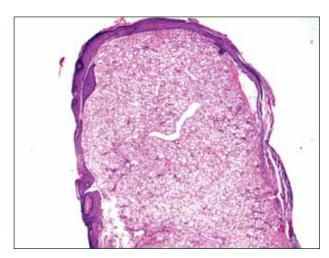

H&E, original magnification ×20.

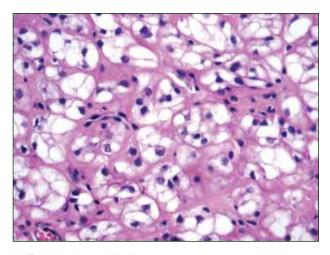

H&E, original magnification ×200.

The best diagnosis is:

- a. balloon cell malignant melanoma
- b. balloon cell nevus
- c. clear cell fibrous papule
- d. clear cell hidradenoma
- e. cutaneous metastasis of clear cell (conventional) renal cell carcinoma

PLEASE TURN TO PAGE 221 FOR DERMATOPATHOLOGY DIAGNOSIS DISCUSSION

Ryan Yu, MD; Samih Salama, MD, FRCPC; Salem Alowami, MB Bch, FRCP

All from the Department of Pathology and Molecular Medicine, McMaster University, Hamilton, Ontario, Canada. Drs. Salama and Alowami also are from St. Joseph's Healthcare, Hamilton.

The authors report no conflict of interest.

Correspondence: Ryan Yu, MD, McMaster University, HSC-2N22B, 1280 Main St W, Hamilton, ON 8S 4K1, Canada (ryan.yu@medportal.ca).

218 CUTIS® WWW.CUTIS.COM

Clear Cell Fibrous Papule

fibrous papule is a common benign lesion that usually presents in adults on the face, especially on the lower portion of the nose. It typically presents as a small (2–5 mm), asymptomatic, flesh-colored, dome-shaped lesion that is firm and nontender. Several histopathologic variants of fibrous papules have been described, including clear cell, granular, epithelioid, hypercellular, pleomorphic, pigmented, and inflammatory. Clear cell fibrous papules are exceedingly rare. On microscopic examination the epidermis may be normal or

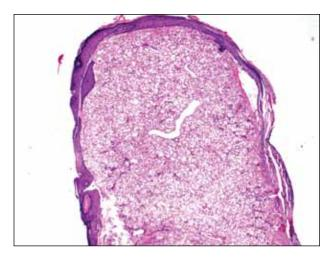

Figure 1. Proliferation of variably sized clear cells of a clear cell fibrous papule with focal epidermal erosion and ectatic vessels (H&E, original magnification ×20).

show some degree of hyperkeratosis and parakeratosis, erosion, ulceration, or crust. The basal layer may show an increase of melanin. The dermis is expanded by a proliferation of clear cells arranged in sheets, clusters, or as single cells (Figure 1). The clear cells show variation in size and shape. The nuclei are small and round without pleomorphism, hyperchromasia, or mitoses. The nuclei may be centrally located or eccentrically displaced by a large intracytoplasmic vacuole (Figure 2). Some clear cells may exhibit finely vacuolated cytoplasm with nuclear scalloping. The surrounding stroma usually consists of sclerotic collagen and dilated blood vessels (Figure 3). Extravasated red blood cells may be present focally. Patchy lymphocytic infiltrates may be found in the stroma at the periphery of the lesion. Periodic acid-Schiff and mucicarmine staining of the clear cells is negative. On immunohistochemistry, the clear cells are diffusely positive for vimentin and negative for cytokeratin AE1/AE3, epithelial membrane antigen, carcinoembryonic antigen, and HMB-45 (human melanoma black 45).^{2,3} The clear cells often are positive for CD68, factor XIIIa, and NKI/C3 (anti-CD63) but also may be negative. The S-100 protein often is negative but may be focally positive.

The differential diagnosis for clear cell fibrous papules is broad but reasonably includes balloon cell nevus, clear cell hidradenoma, and cutaneous metastasis of clear cell (conventional) renal cell

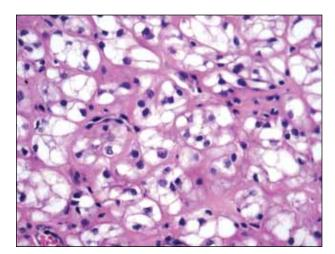

Figure 2. Cells with clear vacuolated cytoplasm and bland, eccentrically displaced nuclei in a clear cell fibrous papule (H&E, original magnification ×200).

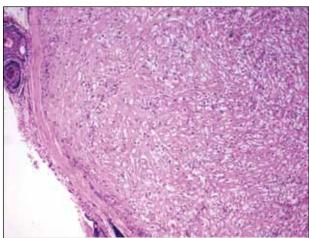

Figure 3. Abundantly fibrous stroma separating clear cells into groups and single units in a clear cell fibrous papule (H&E, original magnification ×40).

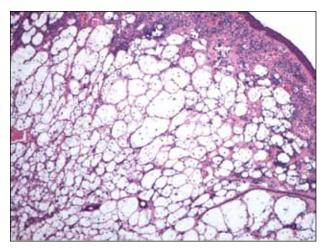

Figure 4. Clear cells with rounder and more centrally located nuclei of a balloon cell nevus. Note the adjacent melanocytes (H&E, original magnification $\times 40$).

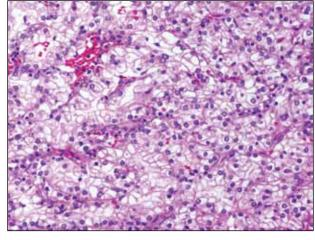

Figure 6. Clear cells and a vascular network of clear cell (conventional) renal cell carcinoma (H&E, original magnification ×100).

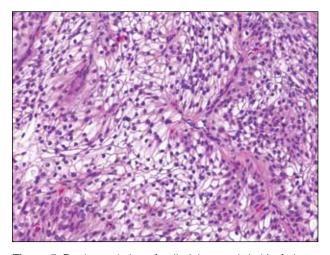

Figure 5. Dual population of cells (clear and dark) of clear cell hidradenoma (H&E, original magnification $\times 100$).

carcinoma (ccRCC). Balloon cell malignant melanoma is not considered strongly in the differential diagnosis because it usually exhibits invasive growth, cytologic atypia, and mitoses, all of which are not characteristic morphologic features of clear cell fibrous papules.

A balloon cell nevus may be difficult to distinguish from a clear cell fibrous papule on routine hematoxylin and eosin staining (Figure 4); however, the nuclei of a balloon cell nevus tend to be more rounded and centrally located. Any junctional nesting or nests of conventional nevus cells in the dermis also help differentiate a balloon cell nevus from a clear cell fibrous papule. Diffusely positive immunostaining for S-100 protein also is indicative of a balloon cell nevus.

Clear cell hidradenoma consists predominantly of cells with clear cytoplasm and small dark nuclei that may closely mimic a clear cell fibrous papule (Figure 5) but often shows a second population of cells with more vesicular nuclei and dark eosinophilic cytoplasm. Cystic spaces containing hyaline material and foci of squamoid change are common, along with occasional tubular lumina that may be prominent or inconspicuous. Further, the tumor cells of clear cell hidradenoma show positive immunostaining for epithelial markers (eg, cytokeratin AE1/AE3, CAM5.2).

Cutaneous metastasis of ccRCC is rare and usually presents clinically as a larger lesion than a clear cell fibrous papule. The cells of ccRCC have moderate to abundant clear cytoplasm and nuclei with varying degrees of pleomorphism (Figure 6). Periodic acid–Schiff staining demonstrates intracytoplasmic glycogen. The stroma is abundantly vascular and extravasated blood cells are frequently observed. On immunohistochemistry, the tumor cells of ccRCC stain positively for cytokeratin AE1/AE3, CAM5.2, epithelial membrane antigen, CD10, and vimentin.

REFERENCES

- 1. Bansal C, Stewart D, Li A, et al. Histologic variants of fibrous papule. *J Cutan Pathol.* 2005;32:424-428.
- 2. Chiang YY, Tsai HH, Lee WR, et al. Clear cell fibrous papule: report of a case mimicking a balloon cell nevus. *J Cutan Pathol.* 2009;36:381-384.
- 3. Lee AN, Stein SL, Cohen LM. Clear cell fibrous papule with NKI/C3 expression: clinical and histologic features in six cases. Am J Dermatopathol. 2005;27:296-300.

222 CUTIS® WWW.CUTIS.COM