NEW VIDEO FROM ...



Robot-assisted laparoscopic myomectomy

With contained extracorporeal C-incision tissue extraction of a myoma in a 39-year-old woman with heavy menstrual bleeding

Arnold P. Advincula, MD

Video editor: Victoria M. Fratto, MD; Videographer: Caroline Key

The management of symptomatic uterine fibroids in the patient desiring conservative surgical therapy can be challenging at times. The advent of robotassisted laparoscopy has provided surgeons with an enabling tool and patients with the option for a minimally invasive approach to myomectomy.

This month's video was produced in order to demonstrate a systematic approach to the robotassisted laparoscopic myomectomy in patients who are candidates. The example case is removal of a 5-cm, intrauterine posterior myoma in a 39-year-old woman (G3P1021) with heavy menstrual bleeding who desires future fertility.

Key objectives of the video include:

Dr. Advincula is the Levine Family Professor of Women's Health and Vice Chair, Department of Obstetrics & Gynecology, Columbia University Medical Center and Chief of Gynecology, Sloane Hospital for Women at New York-Presbyterian Hospital/Columbia University, New York, New York. He serves on the OBG MANAGEMENT Board of Editors.

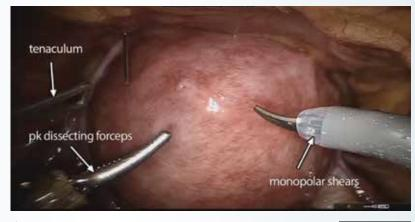

To view the video

Visit Dr. Arnold P. Advincula's Surgical Techniques Video Channel in the Video Library at obgmanagement.com or use the QR code at right >>>>



 understanding the role of radiologic imaging as part of preoperative surgical planning

2. recognizing the key robotic instruments and suture selected to perform the procedure

 discussing robot-specific techniques that facilitate fibroid enucleation and hysterotomy repair.

Also integrated into this video is the application of the ExCITE technique—a manual cold knife tissue extraction technique utilizing an extracorporeal semi-circle "C-incision" approach—for tissue extraction. This technique was featured in an earlier installment of the video channel.¹

I hope that you find this month's video helpful to your surgical practice. [©]

Dr. Advincula reports being a consultant to Blue Endo, CooperSurgical, Intuitive Surgical, and Titan Medical.

Reference

Truong M, Advincula A. Minimally invasive tissue extraction made simple: the Extracorporeal C-Incision Tissue Extraction (ExCITE) technique. OBG Manag. 2014;26(11):56.