

## THE CLINICAL PICTURE

**ELISABETH GÓMEZ-MOYANO, MD, PhD**

Department of Dermatology, Carlos Haya University Hospital, Málaga, Spain

**LUIS M. PÉREZ-BELMONTE, MD, PhD**

Department of Internal Medicine, County Hospital of The Axarquía, Vélez-Málaga, Málaga, Spain

**LEANDRO MARTÍNEZ-PILAR, MD, PhD**

Department of Dermatology, Carlos Haya University Hospital, Málaga, Spain

**DANIEL J. GODOY-DÍAZ, MD**

Department of Dermatology, Carlos Haya University Hospital, Málaga, Spain

# Erythema and atrophy on the tongue

A 26-YEAR-OLD WOMAN was referred to the dermatology department with a 6-month history of a painful burning sensation on the tongue. Examination revealed a reddish, atrophic area on the dorsum of the tongue (FIGURE 1).

She had been treated unsuccessfully with topical antifungal drugs (clotrimazole and nystatin) for a presumed diagnosis of oral candidiasis. Otherwise, her medical history was notable only for occasional episodes of epigastric pain. She did not smoke or drink alcohol.

Fungal culture and oral exfoliative cytology studies were negative.

Laboratory results:

- Red blood cell count  $3.9 \times 10^{12}/L$  (reference range 4.2–5.4)
- Hemoglobin 11.3 g/dL (12–16)
- Mean corpuscular volume 92 fL (80–99)
- Mean corpuscular hemoglobin 29 pg (27–34)
- Iron 14  $\mu\text{g}/\text{dL}$  (37–145),
- Vitamin B<sub>12</sub> 119 pg/dL (250–900)
- Zinc 33  $\mu\text{g}/\text{dL}$  (66–110)
- Serum gastric parietal cell antibody positive
- Serum creatinine and liver enzyme tests were normal.

Biopsy of the gastric mucosa revealed severe atrophic gastritis, so the possibility of atrophy related to gastroesophageal reflux was considered. But the laboratory results and the patient's presentation pointed to iron deficiency and pernicious anemia (due to deficiency of vitamin B<sub>12</sub>). Zinc deficiency is associated with oral burning but not atrophic glossitis.

Based on the patient's symptoms and the testing results, she was given the diagnosis of atrophic glossitis. She was treated with oral iron supplementation, intramuscular injection



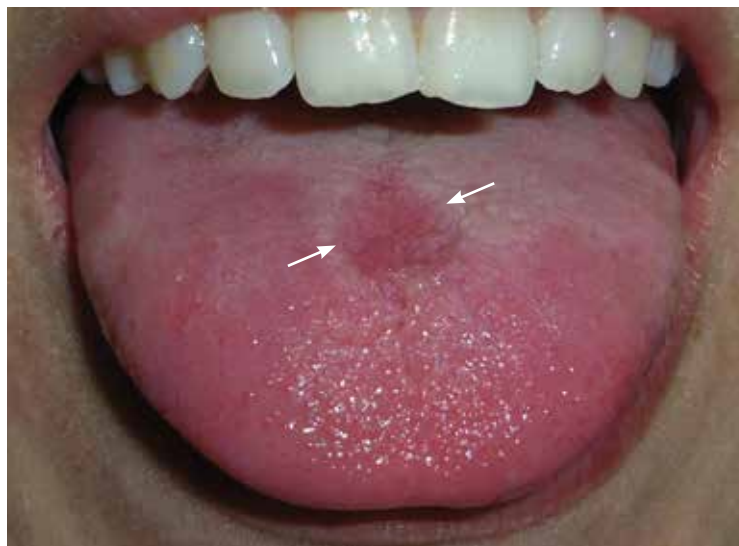

**FIGURE 1.** The patient's tongue had an erythematous, atrophic patch (arrows).

tions of vitamin B<sub>12</sub>, and oral zinc supplementation. The glossitis resolved, and the gastric symptoms improved within 2 months, thus supporting our diagnosis of atrophic glossitis.

## ■ ATROPHIC GLOSSITIS

The diagnosis of abnormalities of the tongue requires a thorough history, including onset and duration, antecedent symptoms, and tobacco and alcohol use. Examination of tongue morphology is also important.<sup>1</sup> Tongue abnormalities related to tobacco use and to alcohol use include leukoplakia, erythroplakia, oral submucosal fibrosis, lichen planus, and oral squamous cell carcinoma.

Atrophic glossitis is often linked to an underlying nutritional deficiency of iron, folic acid, vitamin B<sub>12</sub>, riboflavin, or niacin, although other nutritional deficiencies can be implicated. As noted, zinc deficiency can cause oral burning but not atrophic glossitis,

and it resolves with correction of the underlying deficiency.<sup>2</sup> Cobalamin deficiency is the main cause of atrophic glossitis.

As our patient's presentation illustrated, oral symptoms can be multifactorial. Oral conditions may be an early clinical manifestation of a nutritional deficiency, but they can also reflect an alteration of the gastric mucosa<sup>3</sup>; a bacterial, viral, or fungal infection; neoplastic disease; autoimmune disease; endocrine disorder; local mechanical trauma; exposure to an irritant; or an allergic reaction.<sup>2</sup>

**REFERENCES**

1. Reamy BV, Derby R, Bunt CW. Common tongue conditions in primary care. *Am Fam Physician* 2010; 81:627–634.
2. Chi AC, Neville BW, Krayer JW, Gonsalves WC. Oral manifestations of systemic disease. *Am Fam Physician* 2010; 82:1381–1388.
3. Sun A, Lin HP, Wang YP, Chiang CP. Significant association of deficiency of hemoglobin, iron and vitamin B12, high homocysteine level, and gastric parietal cell antibody positivity with atrophic glossitis. *J Oral Pathol Med* 2012; 41:500–504.

**ADDRESS:** Luis M. Pérez-Belmonte, MD, Department of Internal Medicine, County Hospital of The Axarquía, Finca El Tomillar, s/n 29700, Torre del Mar, Vélez-Málaga, Málaga, Spain; e-mail: luismiguelpb@hotmail.com



9th Annual  
**Obesity Summit**  
Science and Practice of Obesity Management

**October 2 – 3, 2014**

InterContinental Hotel and  
Bank of America Conference Center  
Cleveland, OH



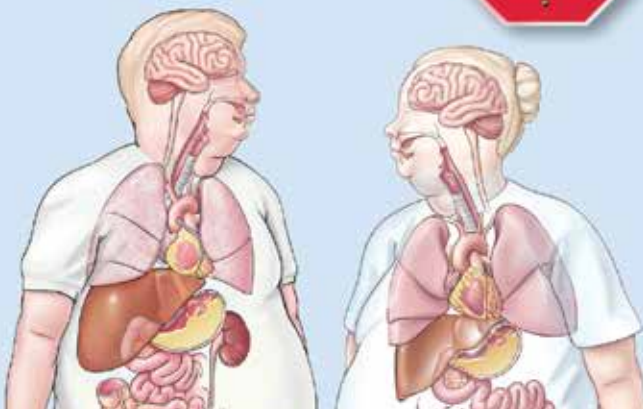

Join us for an engaging learning experience to understand the link between science and patient care

**Featuring these important topics:**

- Are you up-to-date with the new guidelines for obesity treatment?
- Learn about new FDA approved weight loss drugs
- Improve your knowledge in the science of obesity and new discoveries in brown fat
- Identify the link between obesity and arthritis
- Learn about the expanded role of surgery in treating obesity and diabetes
- Discover new web-based mobile tools for obesity management

**Who Should Attend**

Physicians in all specialties including advanced practice nurses, physician assistants, nurses, dieticians, and all allied health professionals interested in learning more about the management of obesity and recent advances in patient care.

**Call for Abstracts**

Clinical and research abstracts are being accepted. Submission deadline is September 5, 2014.

This activity has been approved for AMA PRA Category 1 Credit™.

Sign Up for Updates: [ccfcme.org/GoObesity](http://ccfcme.org/GoObesity)