# **SALVADOR ARIAS-SANTIAGO, MD**

Department of Dermatology, San Cecilio University Hospital, Granada, Spain

#### **HUSEIN HUSEIN-ELAHMED, MD**

Department of Dermatology, San Cecilio University Hospital, Granada, Spain

### JOSÉ ANEIROS-FERNÁNDEZ, MD

Department of Pathology, San Cecilio University Hospital, Granada, Spain

# MARÍA SIERRA GIRÓN-PRIETO, MD

Department of Dermatology, San Cecilio University Hospital, Granada, Spain

#### RAMÓN NARANJO-SINTES. PhD

Department of Dermatology, San Cecilio University Hospital, Granada, Spain

# The Clinical Picture Palmoplantar eruption

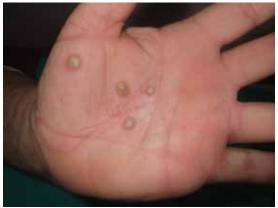

FIGURE 1

38-YEAR-OLD WOMAN presents with recurrent asymptomatic lesions on the palms and soles and on the sides of both feet. The lesions have been developing for 2 months, unaccompanied by fever or other systemic symptoms.

She has a history of episodes of arthritis of the anterior chest wall, which she has treated with nonsteroidal anti-inflammatory drugs (NSAIDs).

Physical examination reveals pustules on the palms and soles (FIGURE 1 and FIGURE 2). No lesions are noted on the oral and genital mu-

Laboratory tests of C-reactive protein, erythrocyte sedimentation rate, viral serologies, and antinuclear antibodies are normal. A pustule culture is negative, and a cutaneous biopsy shows parakeratosis and elongation of rete ridges, neutrophils migrating from papillary capillaries to the epidermis, and spongiform Kogoj pustule.

Thoracic radiography shows increased

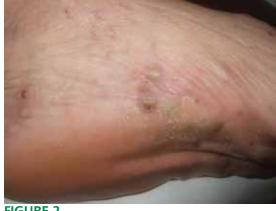

FIGURE 2

density in the sternoclavicular joints, and a three-phase technetium-99m-labeled bone scan and gallium scan reveal radionuclide uptake in the sternoclavicular and manubriosternal joints (FIGURE 3). Computed tomography of the thorax and abdomen reveal no abnormalities.

The key finding is noninfectious inflammatory osteitis in a patient with skin lesions

0.	W/hich	is	the	most	likely	diagnosis	٠,
æ٠	W IIICII	13	uic	most	HKCIY	uragriosis	5 :

- ☐ Pustular psoriasis
- ☐ Impetigo contagiosa
- ☐ Syndrome of synovitis, acne, pustulosis, hyperostosis, osteitis (SAPHO)
- ☐ Dyshidrotic eczema
- ☐ Acute exanthematous pustulosis (drug eruption)

A: SAPHO syndrome is the most likely diagnosis. The presence of pustules and aseptic osteitis of the anterior chest wall is compatible with SAPHO syndrome. Treatment with topical clobetasol propionate (Temovate) for pustules and NSAIDs for osteitis brought a good

**Pustular psoriasis** is an uncommon type of

doi:10.3949/ccjm.77a.09175

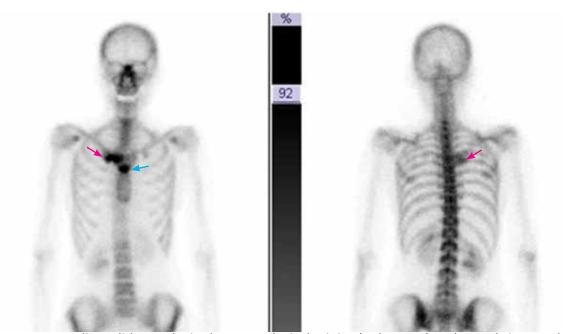

FIGURE 3. Radionuclide uptake in the sternoclavicular joint (red arrows) and manubriosternal joint (blue arrow) was noted on bone scans.

psoriasis characterized by erythema and pustules involving the flexural and anogenital areas. Cutaneous lesions of psoriasis vulgaris may be present before an acute pustular episode. Withdrawal of systemic corticosteroids in a patient with psoriasis has been reported as a precipitating factor.

**Impetigo contagiosa** is a superficial cutaneous infection characterized by an erythematous macule that evolves into a vesicle or pustule. These lesions are more common in children. Culture of the fluid usually reveals *Staphylococcus aureus* or *S pyogenes*.

**Dyshidrotic eczema** is a pruritic vesicular eruption of unknown cause on the palm and soles (bilateral and symmetric). The typical histologic findings are spongiotic and intraepidermal vesicles.

Acute exanthematous pustulosis is a drug-induced reaction characterized by confluent erythema, blisters, and pustules, mucous membrane erosions with fever, and lymphadenopathy. Cultures of the pustules are negative, and biopsy can help confirm the diagnosis of drug eruption.

#### SAPHO SYNDROME

SAPHO syndrome is a rare condition of unknown pathogenesis originally described by Chamot et al<sup>1</sup> in 1987. The onset is usually in young adulthood, and is similar in men and women. It is characterized by synovitis, acne, pustulosis, hyperostosis, and osteitis. Of paramount importance is the finding of a non-infectious inflammatory osteitis in a patient with skin lesions.

# Clinical findings: Pustules plus rheumatic pain

SAPHO syndrome must be suspected when a patient is affected by a pustular skin disease associated with rheumatic pain. If examination shows that the pain is caused by a sterile inflammation of bone or joints, the diagnosis tends to be confirmed.<sup>2</sup>

Osteoarticular involvement tends to be limited to the anterior chest wall. It may include aseptic osteitis, hyperostosis, and symmetrical arthritis. Peripheral and axial osteitis is one of the main characteristics of the syndrome and is found in around 90% of cases.

Cutaneous manifestations are present in two-thirds of patients and consist chiefly of severe acne (acne fulminans, acne conglobata, and hidradenitis suppurativa), pustular psoriasis, and palmoplantar pustulosis. Neutrophilic dermatoses associated with this syndrome include Sweet syndrome and pyoderma

pustular skin disease is associated with rheumatic pain

**Suspect SAPHO** 

syndrome if a

gangrenosum. Acne lesions are usually seen in men, whereas palmoplantar pustulosis is seen in women,<sup>3</sup> often accompanying osteoarticular manifestations.

Radiologic findings in the spine are spondylodiskitis, osteosclerosis, sacroiliac joint involvement, and paravertebral ossification. In anterior chest wall hyperostosis, common findings are bone hypertrophy and sclerosis with a soft-tissue component. Laboratory test results are uncharacteristic, with variable signs of inflammation, and the C-reactive protein and sedimentation rate are usually elevated in the absence of leukocytosis.

## Pathogenesis remains elusive

The pathogenesis of this syndrome remains elusive. Since SAPHO syndrome usually involves the axial skeleton, some investigators have suggested a possible link between the SAPHO syndrome and the seronegative spondyloarthopathies.3 It has also been related to an infection by Propionibacterium acnes and Corynebacterium species,4 which have been isolated in cultures of bone and skin lesions. However, the fact that these bacteria are contaminant agents makes their involvement in the pathogenesis of this syndrome unlikely. More recently, high concentrations of tumor necrosis factor alpha in bone specimens of patients with SAPHO syndrome have been reported, thus highlighting the central role of this cytokine in maintaining inflammation.

### Treatment is to relieve symptoms

Since understanding of the pathogenesis of SAPHO syndrome is limited, a wide range of therapies has been used,<sup>5</sup> mostly to relieve symptoms. These include NSAIDs; steroids; antibiotics; bisphosphonates such as pamidronate (Aredia) and zoledronic acid (Reclast); and immunosuppressors and immunomodulators such as methotrexate (Trexall), leflunomide (Arava), sulfasalazine (Azulfidine), cyclosporine (Sandimmune). The results with these therapies have been quite varied. Good response has been reported with tumor necrosis factor alpha blockers—infliximab (Remicade), etanercept (Enbrel), and adalimumab (Humira).<sup>6</sup>

#### REFERENCES

- Chamot AM, Benhamou CL, Kahn MF, Beraneck L, Kaplan G, Prost A. Acne-pustulosis-hyperostosis-osteitis syndrome. Results of a national survey. 85 cases [in French]. Rev Rhum Mal Osteoartic 1987; 54:187–196.
- Benhamou CL, Chamot AM, Kahn MF. Synovitis-acnepustulosis hyperostosis-osteomyelitis syndrome (SAPHO). A new syndrome among the spondyloarthropathies? Clin Exp Rheumatol 1988; 6:109–112.
- Hayem G, Bouchaud-Chabot A, Benali K, et al. SAPHO syndrome: a long-term follow-up study of 120 cases.
   Semin Arthritis Rheum 1999; 29:159–171.
- Moll C, Hernández MV, Cañete JD, et al. Ilium osteitis as the main manifestation of the SAPHO syndrome: response to infliximab therapy and review of the literature. Semin Arthritis Rheum 2008; 37:299–306.
- Olivieri I, Padula A, Palazzi C. Pharmacological management of SAPHO syndrome. Expert Opin Investig Drugs 2006; 15:1229–1233.
- Arias-Santiago S, Sanchez-Cano D, Callejas-Rubio JL, Fernández-Pugnaire MA, Ortego-Centeno N. Adalimumab treatment for SAPHO syndrome. Acta Derm Venereol 2010: 90:301–302.

ADDRESS: Salvador Arias-Santiago, MD, San Cecilio University Hospital, Av Dr. Olóriz 16, Granada 18012, Spain; e-mail salvadorarias@hotmail.es.

# Cleveland Clinic

LEADERSHIP IN THE FUTURE OF HEALTHCARE.

# **Chairperson Medicine Institute**

The Cleveland Clinic is seeking applicants for Chairperson of our Medicine Institute. The Chair reports directly to the Chief of Staff. This is a major physician leadership and administrative position. The Medicine Institute is one of 23 clinical institutes and includes over 230 physicians within 5 departments: General Internal Medicine (with a section of geriatrics), Hospital Medicine, Infectious Disease, Family Medicine and Community Internal Medicine as well as the Internal Medicine Residency Program. Physicians are located on the Cleveland Clinic main campus and 27 regional sites and 3 community hospitals.

The successful candidate will be a respected experienced clinician with superior leadership and administrative skills, with appropriate academic background to qualify as an Associate or full Professor of Medicine at the Cleveland Clinic Lerner College of Medicine of Case Western Reserve University. The ideal candidate will have experience in the outpatient and inpatient clinical setting as well as an understanding of current health care policy issues and reimbursement.

The Cleveland Clinic is a not-for-profit multispecialty academic medical center that integrates clinical and hospital care with research and education. We provide ongoing primary and specialty medical care to patients in the local and regional areas, as well as national and international consultations for patients with complex medical problems.

Interested candidates should send their CV with a letter of interest to:
Brian F Mandell, MD PhD
Chairman, Medicine Institute Search Committee
Cleveland Clinic NAI-10
9500 Euclid Avenue
Cleveland,Ohio 44195

mandelb@ccf.org or apply online www.clevelandclinic.jobs

The melting-pot culture that has helped establish Cleveland as a vibrant and versatile metropolitan area adds a unique flair to the lifestyle here. The Cleveland area is a very comfortable and affordable place to live with a variety of available activities, excellent school systems, and a great place to raise a family.

Cleveland Clinic is an equal opportunity employer and is committed to increasing the diversity of its faculty. It welcomes nominations of and applications from women and members of minority groups, as well as others who would bring additional dimensions to its research, teaching, and clinical missions.

Smoke/drug-free environment.