THE CLINICAL PICTURE

MANUEL GIL-MOSQUERA, MD Instituto Madrileño de la Salud (IMSALUD), **SERGIO VAÑÓ-GALVÁN, MD**Department of Dermatology, Ramón y Cajal
University Hospital, Madrid, Spain

RUTH GOMEZ-GUERRA, MD
Department of Dermatology, Ramón y Cajal
University Hospital, Madrid, Spain

PEDRO JAÉN, MD

Madrid, Spain

Chief, Department of Dermatology, Ramón y Cajal University Hospital, Madrid, Spain **MARINA GIL-MOSQUERA, MD**

San Carlos University Hospital, Madrid, Spain

The Clinical Picture

Lesions on the hands, high aminotransferase levels

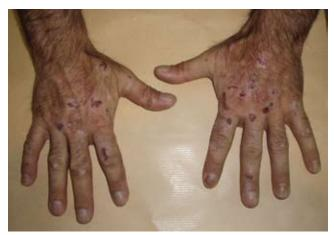

FIGURE 1. Crusted erosions, milia, scars, and considerable hair growth on sun-exposed surfaces of both hands.

64-YEAR-OLD MAN PRESENTS with a 10-day history of painful vesicles and erosions on the dorsa of the hands that appeared after sun exposure (FIGURE 1). He reports that for the past year he has noticed hyperpigmentation and periorbital hypertrichosis (FIGURE 2). He has a history of alcohol abuse and chronic hepatitis B and C infection, and he smokes twenty cigarettes (one pack) per week. He is not taking any medications.

Routine blood tests show mild elevation of aminotransferase levels but no other abnormalities.

Q: Which is the most likely diagnosis?

☐ Addison disease
☐ Lupus erythematosus
☐ Polymorphous light eruption
☐ Porphyria cutanea tarda

doi:10.3949/ccjm.77a.08104

☐ Bullous pemphigoid

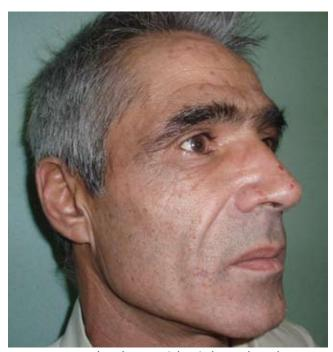

FIGURE 2. Modest hypertrichosis lateral to the eyebrows and several crusted erosions on the nose and forehead are consistent with the diagnosis of porphyria cutanea tarda.

A: Urine testing, including examination under ultraviolet light with a Wood lamp, indicates porphyria cutanea tarda. This is the most common porphyria, occurring mainly in men. Its true prevalence is not known but is estimated to be from 1:5,000 to 1:25,000.¹

There are three types of porphyria cutanea tarda. About 80% of cases are type I, also referred to as "sporadic." In type I, levels of uroporphyrinogen decarboxylase (UROD) in red blood cells are normal, but are low in the liver during episodes of the disease. In type II, UROD levels are about 50% below normal in

all tissues. Type III is similar to type I, except that it occurs in more than one family mem-

The genetic mutation that produces a deficiency of UROD leads to an excess of uroporphyrins and porphyrins that are partially decarboxylated and that irreversibly oxidize. When they are deposited in the skin and the skin is exposed to the sun, they cause the classic cutaneous manifestations.1

Risk factors² for porphyria cutanea tarda can be extrinsic (eg, high iron blood levels,^{2,3} excessive ethanol intake, hepatitis C,^{2,4} human immunodeficiency virus, estrogen use,5 dialysis for end-stage renal disease) or intrinsic (altered iron metabolism or cytochrome P450 function2).

CLINICAL PRESENTATION

The cardinal symptom of porphyria cutanea tarda is photosensitivity, with the development of chronic blistering lesions on sun-exposed areas such as the hands, face, and forearms. Fluid-filled vesicles develop and rupture easily, and the denuded areas become crusted and heal slowly.5 Secondary infections can occur. Previous areas of blisters may appear atrophic, brownish, or violaceous. Small white plagues (milia) are also common and may precede or follow vesicle formation. These cutaneous lesions, however, are not specific to porphyria cutanea tarda and can appear in variegated porphyria and coproporphyria. Hypertrichosis⁵ and hyperpigmentation are usually present, mainly over the cheekbones and around the eyes. Patches of alopecia and hypopigmented sclerodermiform lesions may also be observed.

Porphyria cutanea tarda is usually accompanied by alterations in liver metabolism, affecting mainly aminotransferases and gammaglutamyltransferase. The absence of hepatitis C infection does not rule out porphyria cutanea tarda. About 50% of patients have pathologic structural changes in the liver such as lobular necrosis or fibrotic tracts, and 15% of patients have cirrhosis at presentation.⁶ The risk of hepatocellular carcinoma is clearly increased.⁶ Hepatitis C virus infection, iron overload, and excessive ethanol intake lead to a more severe liver disease.

DIAGNOSIS

The diagnosis of porphyria cutanea tarda is strongly suggested by the characteristic skin lesions in sun-exposed areas, but confirmation requires demonstration of high levels of uroporphyrins or coproporphyrins, or both.

Porphyrins accumulate in the liver, plasma, urine, and feces. Plasma porphyrin levels in porphyria cutanea tarda are usually above 10 μg/dL (normal < 1.4 μg/dL), and plasma fluorescence scanning usually shows a maximum fluorescence emission at an excitation wavelength of 619 nm. In this patient, however, the definitive diagnosis was made by chromatographic separation and the quantification of porphyrins in the urine and feces, which showed a predominance of uroporphyrins and heptacarboxyporphyrins in the urine and an excess of isocoproporphyrins in the feces.1

Analysis of UROD activity in erythrocytes can help determine the type of porphyria cutanea tarda. Type I and type III and porphyria cutanea tarda secondary to hepatotoxin exposure have normal levels, whereas type II and the hepatoerythropoietic form have abnormally low levels. Examination of the urine Some risk with a Wood lamp reveals coral pink fluorescence due to elimination of porphyrins, and this is another diagnostic clue.

Conditions that need to be ruled out in- levels, excessive clude viral infection with hepatitis B or C or human immunodeficiency virus, iron overload, and hereditary hemochromatosis. Serum hepatitis C, alpha fetoprotein level assessment, liver ultrasonography, or even biopsy may be indicated to exclude hepatocellular carcinoma.

factors: high iron blood ethanol intake, estrogen use

TREATMENT

Once secondary causes of porphyria are excluded or treated (eg, advising the patient to avoid alcohol, discontinuing estrogens or iron intake), the next step in management is to reduce the patient's porphyrin and iron loads. Phlebotomy is the standard way to reduce stores of iron throughout the body and particularly in the liver. It works by interrupting iron-mediated oxidative inhibition of hepatic UROD and the oxidation of hepatic porphyrinogens to porphyrinogens.

PORPHYRIA CUTANEA TARDA

This adjustment must be gradual, with about 450 mL of blood removed at intervals of 1 to 2 weeks.⁷ This improves the cutaneous symptoms progressively, with resolution of vesicles in 2 to 3 months, improvement of skin fragility in 6 to 9 months, and normalization of porphyrin levels in 13 months. The scleroderma, atrophy, hyperpigmentation, and hypertrichosis respond more slowly and may take years to resolve.

Porphyria cutanea tarda can recur, usually with new exposure to risk factors. Treatment by phlebotomy may be stopped when the serum ferritin level has reached low-normal levels; the porphyrin levels may not yet be normal at that point but may continue to decline without additional phlebotomy sessions.

If phlebotomy is contraindicated, alternatives include iron chelation with deferoxamine (Desferal),⁷ or a low dose of chloroquine (Aralen) (125–250 mg orally twice a week) or hydroxychloroquine (Plaquenil) (100 mg orally twice a week) to avoid acute hepatic damage that may be caused by the release of large amounts of porphyrins that accompany standard dosing levels.

REFERENCES

- Elder GH. Porphyria cutanea tarda. Semin Liver Dis 1998; 18:67–75.
- Mendez M, Rossetti MV, Del C Batlle AM, Parera VE. The role of inherited and acquired factors in the development of porphyria cutanea tarda in the Argentinean population. J Am Acad Dermatol 2005; 52:417–424.
- Bonkovsky HL, Poh-Fitzpatrick M, Pimstone N, et al. Porphyria cutanea tarda, hepatitis C, and HFE gene mutations in North America. Hepatology 1998; 27:1661–1669.
- Ali A, Zein NN. Hepatitis C infection: a systemic disease with extrahepatic manifestations. Cleve Clin J Med 2005; 72:1005–1016.
- Grossman ME, Poh-Fitzpatrick MB. Porphyria cutanea tarda. diagnosis and management. Med Clin North Am 1980; 64:807–827.
- Cortés JM, Oliva H, Paradinas FJ, Hernandez-Guío C. The pathology of the liver in porphyria cutanea tarda. Histopathology 1980; 4:471–485.
- Rocchi E, Gibertini P, Cassanelli M, et al. Iron removal therapy in porphyria cutanea tarda: phlebotomy versus slow subcutaneous desferrioxamine infusion. Br J Dermatol 1986; 114:621–629.

ADDRESS: Manuel Gil-Mosquera, MD, Department of Dermatology, Ramón y Cajal University Hospital, Carretera Colmenar km 9100, 28034 Madrid, Spain; e-mail vesalio30@hotmail.com.

Dear Doctor:

As editors, we'd like you to look into every issue, every page of the Cleveland Clinic Journal of Medicine.

We'd like to know...

1 How many issu	es do you look into?
Here's our goal:	

✓ All

✓ Most

□Half

□ Few

2 How do you read the average issue? Here's our goal:

Cover-to-cover

☐ Most articles

☐ Selected articles

We put it in writing... please put it in writing for us. We want to hear from you.

CLEVELAND CLINIC JOURNAL OF MEDICINE The Cleveland Clinic Foundation 9500 Euclid Avenue, NA32 Cleveland, Ohio 44195

FAX 216.444.9385 **E-MAIL** ccjm@ccf.org

