THE CLINICAL PICTURE

NANCY F. CRUM-CIANFLONE, MD, MPH * Department of Internal Medicine, Division of Infectious Diseases, Naval Medical Center, San Diego, CA

The Clinical Picture The eyes: A window into the past

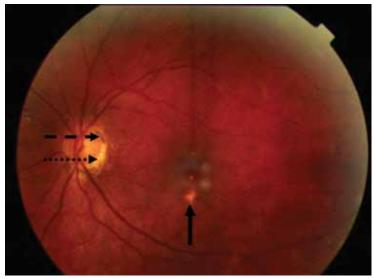

FIGURE 1. The dilated eye examination shows "punchedout," atrophic scars (solid arrow), pigment deposition (dashed arrow), and peripapillary atrophy (dotted arrow).

A 34-YEAR-OLD WOMAN living in southern California presents for a routine physical examination. During the eye examination, the physician notices "spots" on the retina and refers the patient to a retinal specialist.

The patient has no complaints about her vision. She has myopia (-4.5 diopters), corrected with glasses. She has no family history of ocular disease. Her medical history is unremarkable, and she is taking no medications.

A dilated ophthalmoscopic examination of the left fundus (FIGURE 1) reveals atrophic, scar-like lesions that appear to be punched out of the inner choroid (ie, "punched-out"

doi:10.3949/ccjm.77a.09157

lesions), as well as pigment deposition and peripapillary atrophy at the margin of the optic disk. Similar but fewer lesions are noted in the right eye. What is the likely diagnosis?

THE MOST LIKELY DIAGNOSIS

The lesions raise the suspicion of histoplasmosis, but since the patient has no other evidence of histoplasmosis, the likely diagnosis is presumed ocular histoplasmosis syndrome (POHS).

Further questioning reveals that the woman grew up on a farm in the Ohio River valley, one of two areas in the United States where *Histoplasma capsulatum* is highly endemic.¹ (The other area is the Mississippi River valley.)

As this case shows, POHS is important to consider, especially in areas where H capsulatum is not endemic, to avert a lengthy workup for other causes of retinal lesions. It also shows the importance of a thorough history, including previous residences and travel.²

Pathogenesis is uncertain

In histoplasmosis, the infection is acquired by inhalation of microconidia of *H capsulatum*, usually via disruption of the soil (as in farming) and especially in areas where there are bird roosts. Infection is often asymptomatic, and fewer than 1% of people exposed develop a clinical illness 7 to 21 days after exposure.³

In disseminated histoplasmosis, eye involvement manifests as panophthalmitis or uveitis, caused by yeast implantation. The finding of eye lesions typical of histoplasmosis but in the absence of signs of disseminated histoplasmosis—as in POHS—is much more

^{*}The views expressed in this article are those of the author and do not reflect the official policy or position of the US Department of the Navy, the US Department of Defense, or the United States government.

common, seen in perhaps 1% to 5% of residents in highly endemic areas.⁴

The pathogenesis of POHS and its association with histoplasmosis are still unclear.⁴⁻⁷ Some have proposed a cellular immune response to deposited fungal antigens. Others contend that patients with specific human leukocyte antigen types (eg, B7, DR2) may be susceptible.⁴ *H capsulatum* DNA has been isolated in one case of POHS,⁶ and the classic ocular lesions are prevalent in people who live in the Ohio River valley.⁷ Therefore, even though a definitive causative relationship between *H capsulatum* exposure and POHS has not been proven, the ocular lesions are *presumed* to be the result of previous exposure to *H capsulatum*, as in this case.

Establishing the diagnosis of POHS

Most cases of POHS are detected on routine eye examination. The diagnosis is confirmed by a dilated eye examination showing peripheral, punched-out, atrophic scars ("histospots"), which represent focal defects in the Bruch membrane, along with a history of living in an area endemic for H capsulatum. Histo-spots range from 0.2 to 0.7 disk diameters and can occur as single or multiple lesions.8 Most often, both eyes are involved, albeit asymmetrically.⁹ Some areas may contain pigment deposits, as in this case.⁸ Peripapillary atrophy, a thinning of the retina immediately surrounding the head of the optic nerve. is also characteristic of POHS. Active inflammation in the anterior chamber and vitreous are absent.

Although most patients with POHS do not have a documented diagnosis of previous clinical *Histoplasma* infection, they may have a positive histoplasmin skin test, as well as lung, liver, or spleen calcifications. However, skin testing is not recommended as it may exacerbate POHS,⁹ and serologic testing is usually negative.¹⁰

POHS has most commonly been diagnosed in whites ages 20 to 50 (mean age 35). Men and women appear to be equally affected.

The potential for vision loss

Very few patients with ophthalmoscopic evidence of POHS develop visual symptoms.⁷

What questions do you want answered? We want to know what questions you want addressed in "1-Minute Consult." All questions should be on practical, clinical topics. You may submit questions by e-mail, by fax, or by mail. TO SPECIFIC **CLINICAL OUESTIONS** NAME ADDRESS STATE 7IP PHONE EMAIL PLEASE PRINT CLEARLY

> Cleveland Clinic Journal of Medicine, 9500 Euclid Ave., NA32, Cleveland, OH 44195 FAX 216•444•9385 E-MAIL ccjm@ccf.org

Still, there is a risk of choroidal neovascularization at the site of the choroidal scars. These new vessels can hemorrhage, causing impaired central vision (distorted vision, blind spots).

The trigger for choroidal neovascularization is unknown; exposure to fungal antigens and eye surgery such as LASIK have been proposed.¹¹ Choroidal neovascularization usually occurs 10 to 20 years after scar formation and occurs in fewer than 5% of POHS patients.^{10,12}

HOW THE PATIENT WAS MANAGED

Given that the patient had POHS with no evidence of neovascularization, she was fol-

REFERENCES

- Edwards LB, Acquaviva FA, Livesay VT, Cross FW, Palmer CE. An atlas of sensitivity to tuberculin, PPD-B, and histoplasmin in the United States. Am Rev Respir Dis 1969; 99:suppl:1–132.
- 2. Wheat LJ. Histoplasmosis: a review for clinicians from non-endemic areas. Mycoses 2006; 49:274–282.
- Kauffman CA. Histoplasmosis: a clinical and laboratory update. Clin Microbiol Rev 2007; 20:115–132.
- Prasad AG, Van Gelder RN. Presumed ocular histoplasmosis syndrome. Curr Opin Ophthalmol 2005; 16:364–368.
- Ongkosuwito JV, Kortbeek LM, Van der Lelij A, et al. Aetiological study of the presumed ocular histoplasmosis syndrome in the Netherlands. Br J Ophthalmol 1999; 83:535–539.
- Spencer WH, Chan CC, Shen DF, Rao NA. Detection of *Histoplasma capsulatum* DNA in lesions of chronic ocular histoplasmosis syndrome. Arch Ophthalmol 2003; 121:1551–1555.
- Find SL. Ocular histoplasmosis syndrome. Int Ophthalmol Clin1977; 17:75–87.
- McMillan TA, Lashkari K. Ocular histoplasmosis. Int Ophthalmol Clin 1996; 36:179–186.
- Ciulla TA, Piper HC, Xiao M, Wheat LJ. Presumed ocular histoplasmosis syndrome: update on epidemiology, pathogenesis, and photodynamic, antiangiogenic, and surgical therapies. Curr Opin Ophthalmol 2001; 12:442–

lowed with serial visual assessments using an Amsler grid.¹¹ For POHS with choroidal neovascularization, treatment focuses on reducing the risk of vascular complications and includes oral corticosteroids, intravitreal corticosteroid injections, laser photocoagulation, and photodynamic therapy with verteporfin (Visudyne).^{4,10,13–15} Antifungal treatment is not useful, as the lesions are not proven to be caused by active infection.¹⁰

Future treatments may include antiangiogenic drugs and gene therapy.⁹

Since her diagnosis, the patient's visual tests have been stable, with no neovascularization.

449.

- Oliver A, Ciulla TA, Comer GM. New and classic insights into presumed ocular histoplasmosis syndrome and its treatment. Curr Opin Ophthalmol 2005; 16:160–165.
- Trevino R, Salvat R. Preventing reactivation of ocular histoplasmosis: guidance for patients at risk. Optometry 2006; 77:10–16.
- Macular Photocoagulation Study Group. Five-year followup of fellow eyes of individuals with ocular histoplasmosis and unilateral extrafoveal or juxtafoveal choroidal neovascularization. Arch Ophthalmol 1996; 114:677–688.
- Rosenfeld PJ, Saperstein DA, Bressler NM, et al; Verteporfin in Ocular Histoplasmosis Study Group. Photodynamic therapy with verteporfin in ocular histoplasmosis: uncontrolled, open-label 2-year study. Ophthalmology 2004; 111:1725–1733.
- Shah GK, Blinder KJ, Hariprasad SM, et al. Photodynamic therapy for juxtafoveal choroidal neovascularization due to ocular histoplasmosis syndrome. Retina 2005; 25:26–32.
- Rechtman E, Allen VD, Danis RP, Pratt LM, Harris A, Speicher MA. Intravitreal triamcinolone for choroidal neovascularization in ocular histoplasmosis syndrome. Am J Ophthalmol 2003; 136:739–741.

ADDRESS: Nancy Crum-Cianflone, MD, MPH, c/o Clinical Investigation Department (KCA), Naval Medical Center San Diego, 34800 Bob Wilson Drive, Suite 5, San Diego, CA 92134-1005; e-mail nancy.crum@med.navy.mil.

CME CREDIT TEST

Visit WWW.CCJM.ORG Test your knowledge of clinical topics and earn Category I CME Credit

